

# Teaching NeuroImage: Pseudo–Figure-of-4 Sign

Chethan K. Rao, DO, MS, and William O. Tatum, DO

*Neurology*® 2022;98:e326–e327. doi:10.1212/WNL.0000000000013003

## Correspondence

Dr. Tatum  
tatum.william@mayo.edu

**Figure 1** Semiology During Video-EEG Supporting Seizure Onset in the Left Hemisphere



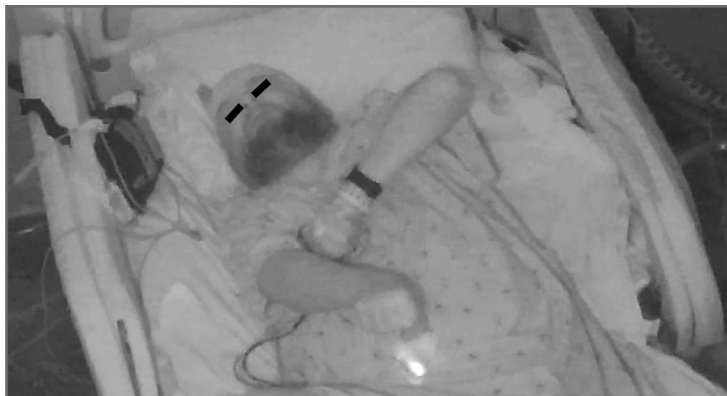

Pseudo–figure-of-4 sign with right arm extended and left arm flexed to reproduce a falsely lateralizing number “4” from left elbow flexion contracture in a patient with focal epilepsy and recurrent focal to bilateral tonic-clonic seizures.

## Case Summary

A 37-year-old right-handed man with spastic quadriparetic cerebral palsy, congenital hydrocephalus, and anxiety was admitted for seizure characterization with video-EEG monitoring. Neurologic examination demonstrated marked upper extremity spasticity and left elbow flexion contracture. Three habitual focal to bilateral tonic-clonic seizures (Figure 1) were recorded on EEG (Figure 2).

Although the figure-of-4 sign in focal to bilateral tonic-clonic seizures is strongly lateralizing contralateral to the tonically extended arm,<sup>1,2</sup> our patient’s left arm spasticity restricted extension, leading to a falsely lateralizing figure-of-4 sign. Semiology remains a cornerstone for clinical decision-making, although it requires individualization for comorbid physical disabilities.

## Study Funding

The authors report no targeted funding.

## Disclosure

C. K. Rao reports no disclosures relevant to the manuscript; W. O. Tatum reports no disclosures relevant to the manuscript. Go to [Neurology.org/N](https://www.neurology.org/N) for full disclosures.

## References

1. Kotagal P, Bleasel A, Geller E, Kankirawatana P, Moorjani BI, Rybicki L. Lateralizing value of asymmetric tonic limb posturing observed in secondarily generalized tonic-clonic seizures. *Epilepsia*. 2000;41(4):457-462.
2. Marshly A, Ewida A, Agarwal R, Younes K, Lüders HO. Ictal motor sequences: lateralization and localization values. *Epilepsia*. 2016;57(3):369-375.

From the Department of Child and Adolescent Neurology (C.K.R.), Mayo Clinic College of Medicine and Health Sciences and Department of Neurology (W.O.T.), Mayo Clinic College of Medicine and Health Sciences, Jacksonville, FL.

Go to [Neurology.org/N](https://www.neurology.org/N) for full disclosures.

## MORE ONLINE

### Teaching slides

[links.lww.com/WNL/B631](https://links.lww.com/WNL/B631)

**Figure 2** Interictal and Ictal EEG Supporting Right Temporal Lobe Epilepsy



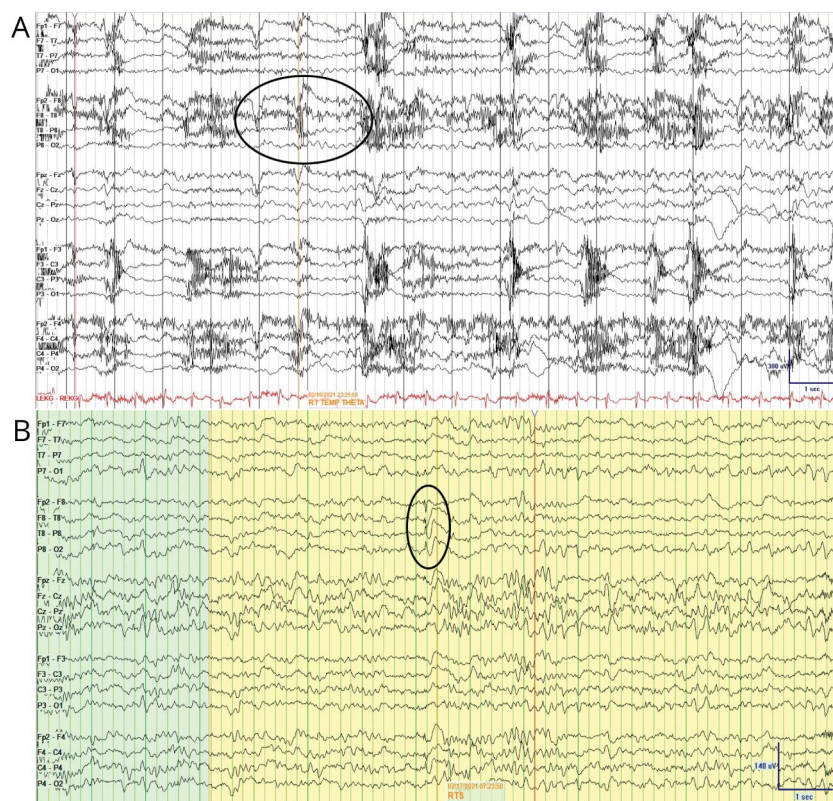

EEG demonstrating (A) right temporal ictal rhythmic theta. Onset was obscured by movement and myogenic artifact and (B) interictal right midtemporal sharp waves.

### Appendix Authors

Name	Location	Contribution
<b>Chethan K. Rao, DO, MS</b>	Mayo Clinic, Jacksonville, FL	Drafting of the manuscript, acquisition of data, manuscript preparation, and literature review
<b>William O. Tatum, DO</b>	Mayo Clinic, Jacksonville, FL	Study concept and design, acquisition of data, and critical revision of the manuscript for important intellectual content

# Neurology<sup>®</sup>

## Teaching NeuroImage: Pseudo–Figure-of-4 Sign

Chethan K. Rao and William O. Tatum

*Neurology* 2022;98:e326-e327 Published Online before print October 21, 2021

DOI 10.1212/WNL.0000000000013003

**This information is current as of October 21, 2021**

<b>Updated Information &amp; Services</b>	including high resolution figures, can be found at: <a href="http://n.neurology.org/content/98/3/e326.full">http://n.neurology.org/content/98/3/e326.full</a>
<b>References</b>	This article cites 2 articles, 0 of which you can access for free at: <a href="http://n.neurology.org/content/98/3/e326.full#ref-list-1">http://n.neurology.org/content/98/3/e326.full#ref-list-1</a>
<b>Subspecialty Collections</b>	This article, along with others on similar topics, appears in the following collection(s): <b>EEG</b> <a href="http://n.neurology.org/cgi/collection/eeg_">http://n.neurology.org/cgi/collection/eeg_</a> <b>EEG; see Epilepsy/Seizures</b> <a href="http://n.neurology.org/cgi/collection/eeg_see_epilepsy-seizures">http://n.neurology.org/cgi/collection/eeg_see_epilepsy-seizures</a> <b>Epilepsy monitoring</b> <a href="http://n.neurology.org/cgi/collection/epilepsy_monitoring_">http://n.neurology.org/cgi/collection/epilepsy_monitoring_</a> <b>Epilepsy semiology</b> <a href="http://n.neurology.org/cgi/collection/epilepsy_semiology">http://n.neurology.org/cgi/collection/epilepsy_semiology</a> <b>Video/ EEG use in epilepsy</b> <a href="http://n.neurology.org/cgi/collection/video__eeg_use_in_epilepsy">http://n.neurology.org/cgi/collection/video__eeg_use_in_epilepsy</a>
<b>Permissions &amp; Licensing</b>	Information about reproducing this article in parts (figures, tables) or in its entirety can be found online at: <a href="http://www.neurology.org/about/about_the_journal#permissions">http://www.neurology.org/about/about_the_journal#permissions</a>
<b>Reprints</b>	Information about ordering reprints can be found online: <a href="http://n.neurology.org/subscribers/advertise">http://n.neurology.org/subscribers/advertise</a>

*Neurology*® is the official journal of the American Academy of Neurology. Published continuously since 1951, it is now a weekly with 48 issues per year. Copyright © 2021 American Academy of Neurology. All rights reserved. Print ISSN: 0028-3878. Online ISSN: 1526-632X.

