Teaching NeuroImages: Erdheim-Chester disease (polyostotic sclerosing histiocytosis)

Prachaya
Srivanitchapoom, MD
Sith Sathornsumetee, MD

Correspondence to
Dr. Sathornsumetee:
sith.sat@mahidol.ac.th

Figure Radiographic findings



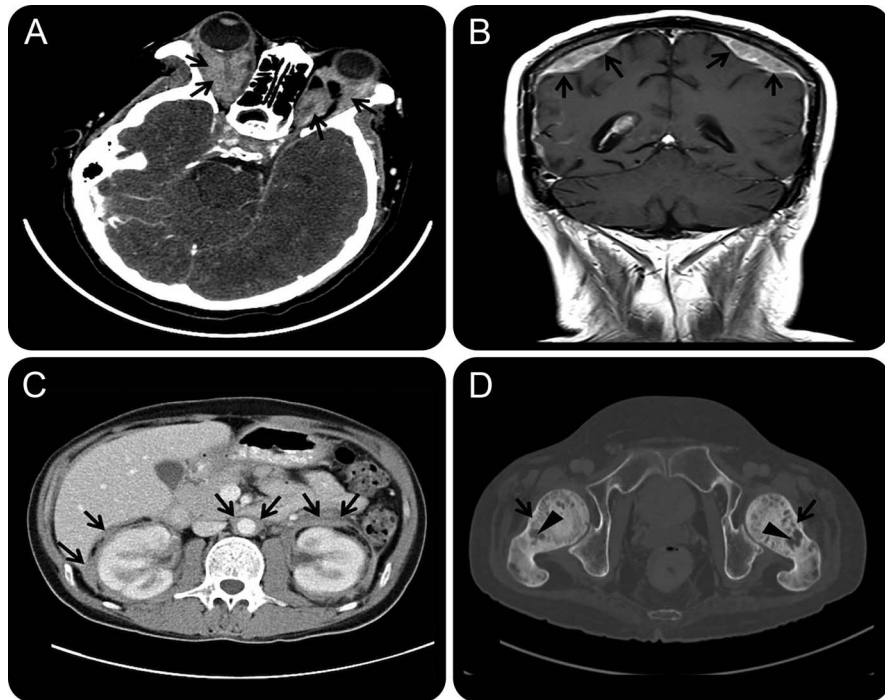

(A) Soft tissue infiltration in bilateral retro-orbital spaces (arrows). (B) Brain MRI demonstrates enhancement of pachymeninges (arrows). (C) Abdominal CT illustrates encasement of bilateral kidneys and aorta by infiltrates (arrows). (D) Pelvic CT shows mixed osteolytic (arrowheads) and osteosclerotic (arrows) lesions of femoral heads.

A 34-year-old man presented with progressive visual loss, diplopia, headache, intermittent fever, and significant weight loss for 7 months. Physical examination revealed bilateral visual loss and exophthalmos with complete ophthalmoplegia. Imaging demonstrated pachymeningeal enhancement, soft tissue infiltration in the retro-orbital spaces and multiple organs including kidneys and abdominal aorta, and mixed osteosclerotic and osteolytic lesions in bilateral femoral heads¹ (figure). Pathologic study of the retro-orbital lesion revealed foamy histiocytes negative for CD1a and S100,² consistent with Erdheim-Chester disease (ECD). The patient was treated with IV methylprednisolone followed by cyclosporine with minimal benefit. Four months later, he died due to sudden unexplained death during sleep. An autopsy was not performed. ECD is a rare, non-Langerhans

histiocytosis characterized by chronic histiocytic infiltration of multiple organs. Common manifestations include bone pain, diabetes insipidus, exophthalmos, and xanthelasma.¹ The nervous system is affected in 25%–50% of patients and can be involved in the extra-axial and intra-axial compartments.^{1,2} Standard treatment has not been established.

AUTHOR CONTRIBUTIONS

Dr. Srivanitchapoom contributed to manuscript preparation by writing the first draft, reviewing, and critiquing. Dr. Sathornsumetee contributed to manuscript preparation by reviewing, critiquing, revising, and editing.

STUDY FUNDING

No targeted funding reported.

DISCLOSURE

The authors report no disclosures relevant to the manuscript. Go to Neurology.org for full disclosures.

Download teaching slides:
Neurology.org

From the Division of Neurology, Department of Medicine (P.S., S.S.), and NANOTEC-Mahidol University, Center of Excellence in Nanotechnology for Cancer Diagnosis and Treatment (S.S.), Faculty of Medicine, Siriraj Hospital, Mahidol University, Bangkok, Thailand.

REFERENCES

1. Diamond EL, Dagna L, Hyman DM, et al. Consensus guidelines for the diagnosis and clinical management of Erdheim-Chester disease. *Blood* 2014;124:483–492.
2. Conley A, Manjila S, Guan H, Guthikonda M, Kupsky WJ, Mittal S. Non-Langerhans cell histiocytosis with isolated CNS involvement: an unusual variant of Erdheim-Chester disease. *Neuropathology* 2010;30:634–647.

Neurology®

Teaching NeuroImages: Erdheim-Chester disease (polyostotic sclerosing histiocytosis)

Prachaya Srivivanitchapoom and Sith Sathornsumetee

Neurology 2015;85:e79-e80

DOI 10.1212/WNL.0000000000001911

This information is current as of September 7, 2015

Updated Information & Services	including high resolution figures, can be found at: http://n.neurology.org/content/85/10/e79.full
Supplementary Material	Supplementary material can be found at: http://n.neurology.org/content/suppl/2015/09/05/WNL.0000000000001911.DC1
References	This article cites 2 articles, 1 of which you can access for free at: http://n.neurology.org/content/85/10/e79.full#ref-list-1
Subspecialty Collections	This article, along with others on similar topics, appears in the following collection(s): CT http://n.neurology.org/cgi/collection/ct Diplopia (double vision) http://n.neurology.org/cgi/collection/diplopia_double_vision Hematologic http://n.neurology.org/cgi/collection/hematologic MRI http://n.neurology.org/cgi/collection/mri Orbit http://n.neurology.org/cgi/collection/orbit
Permissions & Licensing	Information about reproducing this article in parts (figures, tables) or in its entirety can be found online at: http://www.neurology.org/about/about_the_journal#permissions
Reprints	Information about ordering reprints can be found online: http://n.neurology.org/subscribers/advertise

Neurology® is the official journal of the American Academy of Neurology. Published continuously since 1951, it is now a weekly with 48 issues per year. Copyright © 2015 American Academy of Neurology. All rights reserved. Print ISSN: 0028-3878. Online ISSN: 1526-632X.

