Teaching NeuroImages: Acute calcific tendinitis of longus colli mimicking meningismus

Abdulelah M.
Naqshabandi, MD*
Jayashri Srinivasan, MD,
PhD*

Address correspondence and
reprint requests to Dr. Jayashri
Srinivasan, Lahey Clinic, 41 Mall
Road, Burlington, MA 01805
jayashri_srinivasan@lahey.org

Figure Imaging



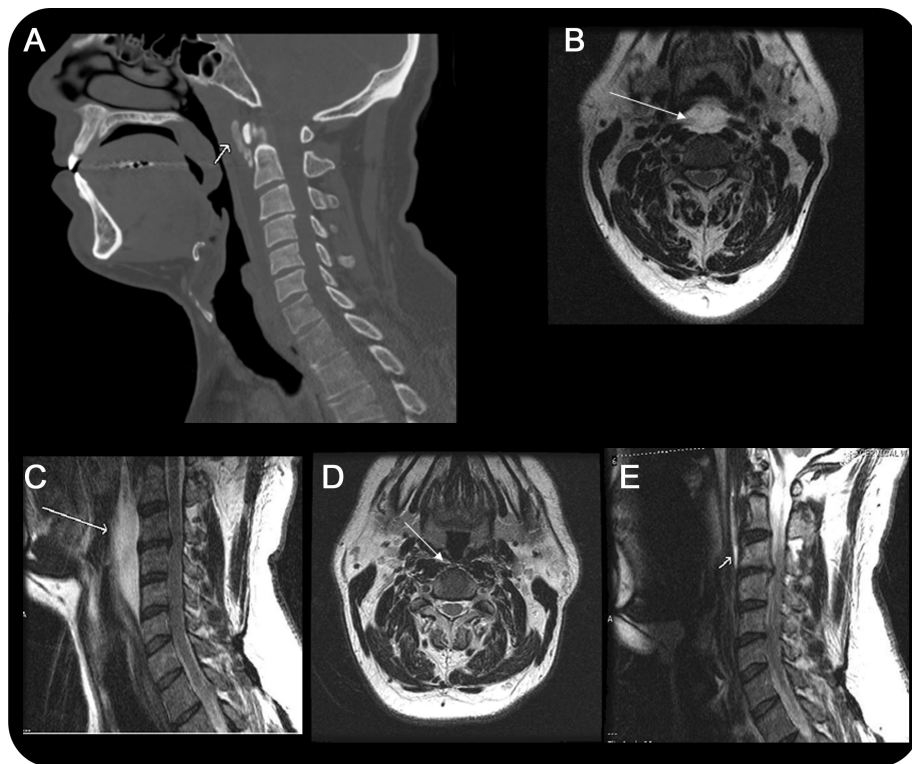

Cervical CT (A) and MRI, T2 axial and sagittal views (B, C), showing calcification and effusion in retropharyngeal space; effusion improved with nonsteroidal anti-inflammatory agents in 4 weeks (D, E).

A 45-year-old man presented with 4 days of occipital headache, fever, and neck pain. Examination revealed neck stiffness. Kernig's and Brudzinski's signs were absent. Head CT was unremarkable. Cervical CT and MRI revealed calcification in retropharyngeal space with soft tissue swelling and effusion (figure). CSF analysis was normal. Abscess was excluded by direct needle aspiration. He was prescribed nonsteroidal anti-inflammatory agents. Repeat MRI in 1 month revealed significant improvement (figure 1). Acute calcific tendinitis of longus colli muscle is

diagnosed by calcification anterior to C1–C2 and prevertebral soft-tissue swelling.^{1,2} Recognition of this benign condition can prevent unnecessary invasive tests.

REFERENCES

1. Park SY, Jin W, Lee SH, Park JS, Yang DM, Ryu KN. Acute retropharyngeal calcific tendinitis: a case report with unusual location of calcification. *Skeletal Radiol* Epub 2010 Feb 19.
2. Southwell K, Hornibrook J, O'Neill-Kerr D. Acute longus colli calcific tendonitis causing neck pain and dysphagia. *Otolaryngol Head Neck Surg* 2008;138:405–406.

*Both authors contributed equally to this work.

From the Department of Neurology, Lahey Clinic and Tufts University School of Medicine, Burlington, MA.

Disclosure: The authors report no disclosures.

Neurology[®]

Teaching *NeuroImages*: Acute calcific tendinitis of longus colli mimicking meningismus

Abdulelah M. Naqshabandi and Jayashri Srinivasan

Neurology 2011;76:e81

DOI 10.1212/WNL.0b013e318217e793

This information is current as of April 25, 2011

Updated Information & Services	including high resolution figures, can be found at: http://n.neurology.org/content/76/17/e81.full
References	This article cites 1 articles, 0 of which you can access for free at: http://n.neurology.org/content/76/17/e81.full#ref-list-1
Subspecialty Collections	This article, along with others on similar topics, appears in the following collection(s): Abscess http://n.neurology.org/cgi/collection/abscess All Infections http://n.neurology.org/cgi/collection/all_infections All Neurotology http://n.neurology.org/cgi/collection/all_neurotology Meningitis http://n.neurology.org/cgi/collection/meningitis MRI http://n.neurology.org/cgi/collection/mri
Permissions & Licensing	Information about reproducing this article in parts (figures, tables) or in its entirety can be found online at: http://www.neurology.org/about/about_the_journal#permissions
Reprints	Information about ordering reprints can be found online: http://n.neurology.org/subscribers/advertise

Neurology® is the official journal of the American Academy of Neurology. Published continuously since 1951, it is now a weekly with 48 issues per year. Copyright © 2011 by AAN Enterprises, Inc.. All rights reserved. Print ISSN: 0028-3878. Online ISSN: 1526-632X.

