

Unilateral acroparesthesias

An unusual presentation of an acute stroke

Timothy S. Lo, MD, MPH; and Olajide Williams, MD, MS

A 51-year-old right-handed man with hypertension but on no medications presented the day after the acute onset of numbness in the fingertips of his left hand. The acroparesthesias were limited to the distal aspects of the left third and fourth fingers. Neurologic examination revealed decreased sensation to light touch and pinprick in the left third and fourth distal phalanges. Two-point discrimination was impaired, and stereognosis and graphesthesia were not tested. The remainder of the examination was otherwise normal. Head CT was normal at presentation. The next day, diffusion-weighted MRI of the brain showed a restricted high signal area in the right somatosensory cortex. His symptoms re-

solved over the course of 3 days. EKG, carotid ultrasonography, Holter monitoring, and transesophageal echocardiography were normal. He was discharged on aspirin and metoprolol.

Reports of pure sensory strokes by a cortical lesion are rare.^{1,2} Oftentimes, vague complaints of dysesthesias and paresthesias involving the fingertips and hands are attributed to compressive neuropathies such as carpal tunnel syndrome, cervical radiculopathy, a distal peripheral neuropathy, or hyperventilation syndromes. Contralateral sensory deficit involving the face, arm, and leg are attributed predominantly to thalamic lesions. When one or two parts of the contralateral side are involved, the local-

ization of the lesion by clinical examination is more questionable. In this patient, the pure sensory stroke was due to a small infarction in the cortical territory of the middle cerebral artery caused, presumably, by an embolic source. Although no etiology for our patient's stroke was found on further evaluation, carotid embolic sources should be pursued, especially in the setting of recurrent paresthesias (figure).

References

1. Derouesne C, Mas JL, Bolgert F, Castaigne P. Pure sensory stroke caused by a small cortical infarct in the middle cerebral artery territory. *Stroke* 1984;15:660-662.
2. Kim JS. Pure sensory stroke: clinical-radiological correlates of 21 cases. *Stroke* 1992;23:983-987.

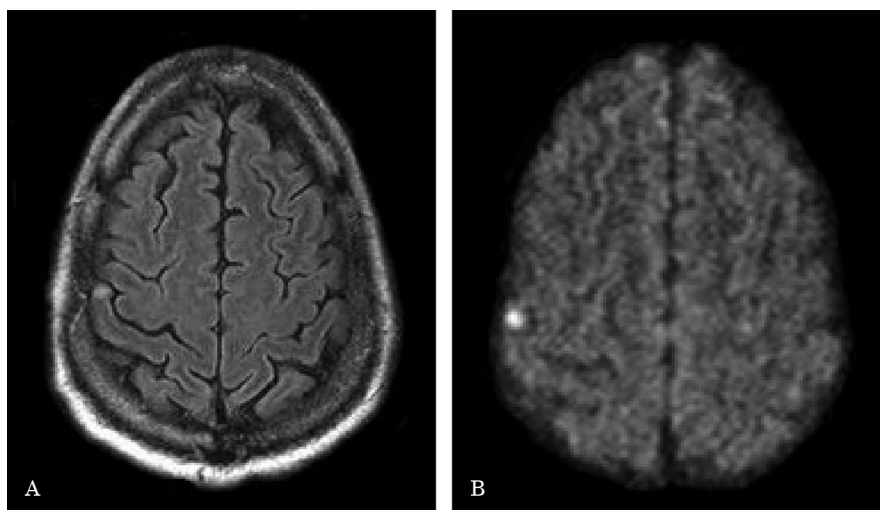

Figure. (A) Small focal area of increased signal in the right sensory cortex on axial T2-weighted MR image. (B) Diffusion-weighted imaging showing increased intensity in corresponding region consistent with acute infarction.

From Columbia University Medical Center, New York, NY.

Disclosure: The authors report no conflicts of interest.

Address correspondence and reprint requests to Dr. Timothy S. Lo, 15 Parkman Street, Massachusetts General Hospital Pain Center, WACC 324, Boston, MA 02114; e-mail: timothy_s_lo@yahoo.com

August (2 of 2) 2006 NEUROLOGY 67 E9

Neurology[®]

Unilateral acroparesthesias: An unusual presentation of an acute stroke

Timothy S. Lo and Olajide Williams

Neurology 2006;67;E9

DOI 10.1212/01.wnl.0000230143.34760.64

This information is current as of August 21, 2006

Updated Information & Services	including high resolution figures, can be found at: http://n.neurology.org/content/67/4/E9.full
References	This article cites 2 articles, 2 of which you can access for free at: http://n.neurology.org/content/67/4/E9.full#ref-list-1
Subspecialty Collections	This article, along with others on similar topics, appears in the following collection(s): All Cerebrovascular disease/Stroke http://n.neurology.org/cgi/collection/all_cerebrovascular_disease_stroke Central pain http://n.neurology.org/cgi/collection/central_pain Infarction http://n.neurology.org/cgi/collection/infarction MRI http://n.neurology.org/cgi/collection/mri
Permissions & Licensing	Information about reproducing this article in parts (figures, tables) or in its entirety can be found online at: http://www.neurology.org/about/about_the_journal#permissions
Reprints	Information about ordering reprints can be found online: http://n.neurology.org/subscribers/advertise

Neurology® is the official journal of the American Academy of Neurology. Published continuously since 1951, it is now a weekly with 48 issues per year. Copyright . All rights reserved. Print ISSN: 0028-3878. Online ISSN: 1526-632X.

