

How should imaging be used in Parkinson disease?

Ravina et al. describe how PET and SPECT imaging methods have been used as biomarkers in PD. The authors conclude that there are insufficient data to support the routine use of these imaging techniques as diagnostic tools or surrogate markers and suggest changes in the design and execution of future imaging studies.

see page 208

Duodenal levodopa infusion vs oral polypharmacy in PD

In a randomized crossover trial in 24 patients with advanced Parkinson disease (PD), Nyholm et al. compared intraduodenal infusion of a levodopa/carbidopa gel with individualized conventional combination treatments. Infusion decreased “off” state, and increased “on” state without increasing dyskinesias; it also improved quality of life.

see page 216

The accompanying editorial by M. Maral Mouradian notes that the search goes on for ways to stimulate striatal dopamine receptors pharmacologically in a sustained manner with a method that can be handled by parkinsonian patients and their caregivers. The Nyholm et al. study used a gel formulation that reduces the volume of infusion 10-fold, allowing it to be delivered with a portable pump, and eliminates the need for carbidopa. There were limitations to this study: it was not double-blinded or placebo-controlled and the patients used rescue medications as needed. Nonetheless, effective duodenal infusion may be an alternative for parkinsonian patients who cannot tolerate or handle subcutaneous apomorphine infusions or who are poor candidates for deep brain stimulation.

see page 182

Decreased atrophy rate with IFN β -1a

In a study including 386 patients followed for 3 years, Hardmeier et al. showed that from 4 months onward, the rate of brain atrophy was lower than in the first 4 months of treatment with IFN β -1a and in the pre-treatment period. Early in the treatment period, atrophy measurements may be confounded by resolution of inflammatory edema or more remote effects of previous parenchymal damage. These results provide more evidence for sustained, but partial, effectiveness of IFN β -1a in limiting CNS tissue loss.

see page 236

Periventricular heterotopia and Ehlers-Danlos syndrome



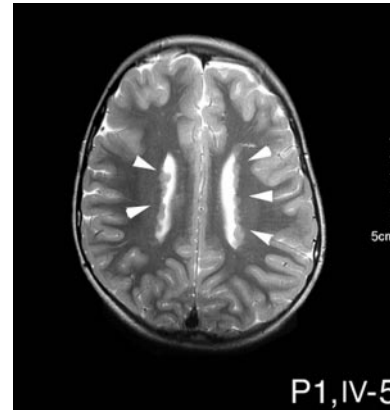

MRI of an individual with the Ehlers-Danlos variant of periventricular heterotopia. Bilateral gray matter nodules, lining the ventricles in frontal cortex (white arrowheads).

Mutations in the actin-binding protein filamin A cause an X-linked form of periventricular heterotopia. Sheen et al. now report that disruption of this gene in individuals with periventricular heterotopia is associated with an Ehlers-Danlos syndrome phenotype: joint hypermobility, hyperextensible skin, and aortic aneurysms.

see page 254

Blood pressure and hippocampal atrophy on MRI

den Heijer et al. found that blood pressure levels were associated with hippocampal and amygdalar atrophy in 511 nondemented elderly: both higher diastolic pressure in untreated hypertension and low diastolic pressure in treated hypertension were associated with atrophy. Thus, vascular factors may contribute to the atrophy of structures affected by Alzheimer pathology.

see page 263

Vascular risk factors and dementia

Whitmer et al. examined diabetes, high cholesterol, smoking, and hypertension in 8,845 middle-aged participants and found that the presence of multiple cardiovascular risk factors at mid-life substantially increased risk of late-life dementia in a dose dependent manner: from 1.27 for one risk factor to 2.37 for all four.

see page 277

continued on page 181

Effect of corticosteroids on memory functions

Brunner et al. studied patients receiving steroid therapy for multiple sclerosis or optic neuritis and demonstrated a selective, reversible impairment of long-term memory.

see page 335

The accompanying editorial by Roozendaal and de Quervain notes that these findings are similar to those of basic and preclinical research examining the physiological effects of acute stress and stress hormones on memory. Emotionally arousing events, which induce the release of endogenous stress hormones, are usually well remembered; emotionally neutral experiences are less well remembered. However, it is not known whether the cognitive impairment induced by longer treatment periods with high doses of glucocorticoids are also attributable solely to influences on memory retrieval, and thus fully reversible, or whether in those conditions some irreversible neurologic damage may occur.

see page 184

Treatment of musician's dystonia

Schuele et al. review their use of botulinum toxin injections for musicians with focal task-specific dystonia (FTSD). One third of patients had sustained benefit in performance ability for up to 7 years.

see page 341

The accompanying editorial by Pullman and Hristova notes that musicians are prone to FTSD due to their intense training and years of performing complex repetitive movements. While FTSD occurs in 1:3,400 in the general population it is 1:200 among musicians. They present perspective from celebrated pianist, Leon Fleischer, who was forced to radically alter his performing career. FTSD may be caused by plastic reorganization of the cortex that may lead to better performance, but may set the stage for dystonia. They further emphasize the heterogeneity of the Schuele et al. study population: a large number of musicians and a wide variety of instruments. This study leaves open questions about the typical dystonia muscle patterns and botulinum toxin type A doses for each type of instrument and FTSD but overall presents a nice overview of current therapy for musician's dystonia.

see page 186

Intracranial meningioma and ionizing radiation

The Phillips et al. population-based case-control study (200 cases and 400 controls) did not identify an association of meningioma with diagnostic studies or occupational exposure. Radiation therapy to the head or neck was associated with meningioma.

see page 350

Valproate: An emerging option for status epilepticus



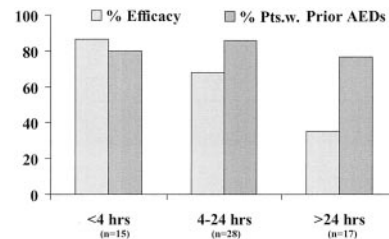

Efficacy based on time of treatment.

Limdi et al. studied the use of valproate in patients with status epilepticus refractory to conventional therapy. Over 60% of patients responded and rapid IV administration proved to be well tolerated.

see page 353

NEUROLOGY INVITES "CLINICAL TRIALS RECRUITING" ANNOUNCEMENTS

Neurology now publishes a "Clinical Trials Recruiting" print and online section. This section is prominently displayed on the cover, in the Table of Contents, and on the *Neurology* Web site home page.

Neurology has the widest readership of any neurological journal, and *Neurology* online receives heavy traffic from the public. This online section has open access and is featured on the *Neurology* home page.

Line ads can be placed at no charge and display ads [full or 1/2 page] can also be placed for a fee. The ad must be IRB approved before submission. Contact ctrecruiting@urmc.rochester.edu or click on "Clinical Trials Recruiting" on the home page [www.neurology.org] for more information.

Neurology[®]

January 25 Highlights
Neurology 2005;64;180-181
DOI 10.1212/WNL.64.2.180

This information is current as of January 24, 2005

Updated Information & Services	including high resolution figures, can be found at: http://n.neurology.org/content/64/2/180.full
Citations	This article has been cited by 1 HighWire-hosted articles: http://n.neurology.org/content/64/2/180.full##otherarticles
Permissions & Licensing	Information about reproducing this article in parts (figures, tables) or in its entirety can be found online at: http://www.neurology.org/about/about_the_journal#permissions
Reprints	Information about ordering reprints can be found online: http://n.neurology.org/subscribers/advertise

Neurology® is the official journal of the American Academy of Neurology. Published continuously since 1951, it is now a weekly with 48 issues per year. Copyright . All rights reserved. Print ISSN: 0028-3878. Online ISSN: 1526-632X.

