



TABLE OF CONTENTS

Volume 98, Number 8, February 22, 2022

Neurology.org/N

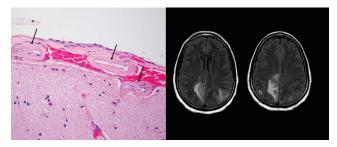

Cover Image

Biopsy (left) and FLAIR (right) from a patient with probable cerebral amyloid angiopathy-related inflammation. Stylized by Kaitlyn Aman Ramm, Digital Multimedia/Graphics Coordinator.

See page 330

In Focus

- 299 Spotlight on the February 22 Issue
- 300 This Week's Neurology® Podcast

Editorials

301 Risk of Acute Ischemic Stroke in Patients 65 and Older Is Early After COVID-19 Diagnosis

A.N. Simpkins and A. Lekoubou

303 Could Exercise Be the Answer? Disease Modification With Long-term Regular Physical Activity in Parkinson Disease

M.K.Y. Mak and H.B. Schwarz

Research Articles: Short Format

Full articles at Neurology.org/N

305 COVID-19 and Risk of Acute Ischemic Stroke Among Medicare Beneficiaries Aged 65 Years or Older: Self-Controlled Case Series Study

Q. Yang, X. Tong, M.G. George, A. Chang, and R.K. Merritt

306 Prevalence and Significance of Impaired Microvascular Tissue Reperfusion Despite Macrovascular Angiographic Reperfusion (No-Reflow)

> F.C. Ng, L. Churilov, N. Yassi, T.J. Kleinig, V. Thijs, T. Wu, D. Shah, H. Dewey, G. Sharma, P. Desmond, B. Yan, M. Parsons, G. Donnan, S. Davis, P. Mitchell, and B. Campbell

Class of Evidence

Ahead of Print Articles and Editorials

NPub.org/aheadofprint

Variations in Seizure Frequency During Pregnancy and Postpartum by Epilepsy Type

P.E. Voinescu, A.N. Ehlert, C.P. Bay, S. Allien, and P.B. Pennell

CME Course Patient Page Podcast

OB Association of Head Injury With Late-Onset Epilepsy: Results From the Atherosclerosis Risk in Communities Cohort

A.L.C. Schneider, R.F. Gottesman, G.L. Krauss, J. Guggar, R. Diaz-Arrastia, A. Kucharska-Newton, J. Huang, and E.L. Johnson

■ Class of Evidence Infographic

309 Hidden Objective Memory Deficits Behind Subjective Memory Complaints in Patients With Temporal Lobe Epilepsy

B. Lemesle, E.J. Barbeau, E. Milongo Rigal, M. Denuelle, L. Valton, J. Pariente, and J. Curot

Association of Sleep, Neuropsychological Performance, and Gray Matter Volume With Glymphatic Function in Community-Dwelling Older Adults

T.Y. Siow, C.H. Toh, J.-L. Hsu, G.-H. Liu, S.-H. Lee, N.-H. Chen, C.J. Fu, M. Castillo, and J.-T. Fang

CME Course

Neural Variability in the Prefrontal Cortex as a Reflection of Neural Flexibility and Stability in Patients With Parkinson Disease

I. Maidan, R. Hacham, I. Galperin, N. Giladi, R. Holtzer, J.M. Hausdorff, and A. Mirelman

Class of Evidence

Association of Fecal and Plasma Levels of Short-Chain Fatty Acids With Gut Microbiota and Clinical Severity in Patients With Parkinson Disease

S.-J. Chen, C.-C. Chen, H.-Y. Liao, Y.-T. Lin, Y.-W. Wu, J.-M. Liou, M.-S. Wu, C.-H. Kuo, and C.-H. Lin

OPEN ACCESS a Class of Evidence

213 Long-term Effect of Regular Physical Activity and Exercise Habits in Patients With Early Parkinson Disease

K. Tsukita, H. Sakamaki-Tsukita, and R. Takahashi

OPEN ACCESS Editorial, p. 303 Class of Evidence

Contemporary Issues in Practice, Education, & Research

Pipeline With Insights From Undergraduate
Neuroscience Students

M.T. Minen, K. Kaplan, S. Akter, D. Khanns, T. Ostendorf, C.E. Rheaume, S. Friedman, and R.E. Wells

Continued

Humanities in Neurology

324 **Summer Picnics** E. Zhang

Neurolmages

325 **Hemiparkinsonism Secondary to Giant Aneurysm**A. Gonçalves, J. Oliveira, R. Simões, N. Canas, and J. Vale

Resident & Fellow Section

327 Resident & Fellow Rounds: February 2022
R.E. Strowd III and W. Aamodt

Clinical Reasoning: A 55-Year-Old Woman With Recurrent Episodes of Aphasia and Vision Changes
V. Jeanneret, S. Neill, J.G. Greene, O. Groover, and C.S. Kase
Infographic

Pearls & Oy-sters: Delayed Diagnosis of Acute Motor
 Axonal Neuropathy With Cardiac Arrest
 S. Marzoughi, L. Marulanda, D. Ngo, and T. Chen

e872 Teaching NeuroImage: Rapid Identification of Infectious Optic Neuritis by Next-Generation Sequencing

Y. Huang, Y. Liu, Y. Liu, Q. Li, X. Fu, L. Zou, and Q. Xu OPEN ACCESS

e875 **Teaching Video NeuroImage: Reflex Epilepsy:** Seizures Induced by Vigorous Exercise

J.R. McLaren, F.A. Nascimento, and E.A. Thiele

Video

Patient Page

e876 Seizure Worsening During Pregnancy: Who Is at Risk?

S. Karceski

Disputes & Debates: Editors' Choice

- 340 Editors' Note: Burden of Chronic and Acute Conditions and Symptoms in People With Epilepsy A. Ganesh and S. Galetta
- 340 Reader Response: Burden of Chronic and Acute Conditions and Symptoms in People With Epilepsy D. Garg
- Author Response: Burden of Chronic and Acute Conditions and Symptoms in People with Epilepsy

W.P. Bensken

Corrections

- 341 Recovery and Prediction of Bimanual Hand Use After Stroke
- 341 High Prevalence of Neutralizing Antibodies After Long-term Botulinum Neurotoxin Therapy

Department

In the Next Issue of Neurology®

Visit the Neurology® Website at Neurology.org/N

- More article-based content on home pages
- Streamlined menus and navigation
- Enhanced blog sections for specialty areas
- Same experience on desktop, tablet, and mobile devices
- Improved article reading experience; links more evident (pdf, analytics, social media)
- Neurology[®] Clinical Practice initiative "Practice Current" global surveys will be accessible across sites
 - Find Neurology® on Facebook: http://tinyurl.com/neurologyfan
 - **y** Follow Neurology® on Twitter: https://twitter.com/GreenJournal



98 (8) *Neurology* 2022;98;e876-341

This information is current as of January 1, 2022

Updated Information & including high resolution figures, can be found at:

Services http://n.neurology.org/content/98/8.full

Permissions & Licensing Information about reproducing this article in parts (figures, tables) or in its entirety can be

found online at:

http://www.neurology.org/about/about_the_journal#permissions

Reprints Information about ordering reprints can be found online:

http://n.neurology.org/subscribers/advertise

Neurology ® is the official journal of the American Academy of Neurology. Published continuously since 1951, it is now a weekly with 48 issues per year. Copyright . All rights reserved. Print ISSN: 0028-3878. Online ISSN: 1526-632X.

