Teaching NeuroImage: Drug Refractory Epilepsy With Developmental Dysarthria Due to Bilateral Perisylvian Polymicrogyria

Manda Goveen, MD, Ayush Agarwal, DM, Ajay Garg, MD, and Achal Kumar Srivastava, DM

Neurology® 2022;98:903-904. doi:10.1212/WNL.0000000000200665

Correspondence

Dr. Agarwal ayushthetaurian@gmail.com

Figure 1 Axial (A), Coronal (B), and Sagittal (C) T1-Weighted Images Show Undulations and Irregularity of the Cortical Surface Along Bilateral Sylvian Fissures and Superior Temporal Sulci

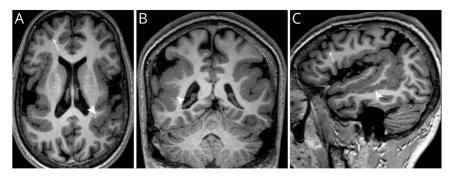

Apparent thickening of polymicrogyric cortex and stippling and irregularity at the gray-white matter junction (arrowheads) are also seen compared with frontal polar gray matter (arrows).

A 15-year-old boy presented with 5 years of refractory focal seizures with 4–6 episodes per day. The seizure semiology was described as numbness of the left half of the body followed by tonic posturing and head version to left with loss of awareness lasting for 30 seconds. Additional symptoms included cognitive impairment with delayed and dysarthric speech. Neuro-psychological assessment revealed impaired intellectual and cognitive ability. MRI of the brain demonstrated bilateral perisylvian polymicrogyria (Figure, A–C). BPP is a cortical development malformation characterized by widened Sylvian fissures with an increased number of abnormally small gyri and shallow sulci. Patients present with dysarthria and refractory seizures. 2

Study Funding

The authors report no targeted funding

Disclosure

The authors report no disclosures relevant to the manuscript. Go to Neurology.org/N for full disclosures.

Publication History

Received by *Neurology* November 4, 2021. Accepted in final form March 16, 2022. Submitted and externally peer reviewed. The handling editor was Roy Strowd III, MD, Med, MS.

MORE ONLINE

Teaching slides links.lww.com/WNL/ B913

From the Departments of Neurology (M.G., A.A., A.K.S.) and Neuroradiology (A.G.), All India Institute of Medical Sciences, New Delhi. Go to Neurology.org/N for full disclosures.

Appendix	Authors	
Name	Location	Contribution
Manda Goveen, MD	Department of Neurology, All India Institute of Medical Sciences, New Delhi	Major role in the acquisition of data and study concept or design
Ayush Agarwal, DM	Department of Neurology, All India Institute of Medical Sciences, New Delhi	Drafting/revision of the manuscript for content, including medical writing for content; major role in the acquisition of data; study concept or design; and analysis or interpretation of data
Ajay Garg, MD	Department of Neuroradiology, All India Institute of Medical Sciences, New Delhi	Major role in the acquisition of data and analysis or interpretation of data

Achal Department of Neurology, All Drafting/revision of the Kumar India Institute of Medical manuscript for content, Srivastava, Sciences, New Delhi including medical writing for content; major role is the acquisition of data.
in the acquisition of dat and study concept or design

- Friede RL. Developmental Neuropathology. 2nd ed. Springer; 1989.
- Barkovich AJ, Hevner R, Guerrini R. Syndromes of bilateral symmetrical polymicrogyria. AJNR Am J Neuroradiol. 1999;20(10):1814-1821.

Read Capitol Hill Report: Be Informed, Get Engaged

From the halls of Congress to the offices of regulatory agencies, AAN members and advocacy staff are working tirelessly to represent the needs of you and your patients. Stay up to date with Capitol Hill Report at AAN.com/view/HillReport, or on Twitter at #AANadvocacy.

Cultivating Leaders. Building Neurology's Future.

AAN Leadership Development Programs incorporate training, personalized coaching, and mentoring, that inspires and transforms neurologists into the change leaders of tomorrow. Explore the many AAN leadership programs at AAN.com/Lead.

Share Your Artistic Expressions in Neurology 'Visions'

AAN members are urged to submit medically or scientifically related artistic images, such as photographs, photomicrographs, and paintings, to the "Visions" section of Neurology®. These images are creative in nature, rather than the medically instructive images published in the NeuroImages section. The image or series of up to six images may be black and white or color and must fit into one published journal page. Accompanying description should be 100 words or less; the title should be a maximum of 140 characters including spaces and punctuation.

Please access the Author Center at NPub.org/authors for full submission information.



Teaching NeuroImage: Drug Refractory Epilepsy With Developmental Dysarthria Due to Bilateral Perisylvian Polymicrogyria

Manda Goveen, Ayush Agarwal, Ajay Garg, et al.

Neurology 2022;98;903-904 Published Online before print April 4, 2022

DOI 10.1212/WNL.000000000200665

This information is current as of April 4, 2022

Updated Information & including high resolution figures, can be found at:

Services http://n.neurology.org/content/98/21/903.full

References This article cites 1 articles, 1 of which you can access for free at:

http://n.neurology.org/content/98/21/903.full#ref-list-1

Subspecialty Collections This article, along with others on similar topics, appears in the

following collection(s): **All Epilepsy/Seizures**

http://n.neurology.org/cgi/collection/all_epilepsy_seizures

Complex partial seizures

http://n.neurology.org/cgi/collection/complex_partial_seizures

Cortical dysplasia

http://n.neurology.org/cgi/collection/cortical_dysplasia

Cortical localization

 $\underline{http://n.neurology.org/cgi/collection/cortical_localization}$

MKI

http://n.neurology.org/cgi/collection/mri

Permissions & Licensing Information about reproducing this article in parts (figures, tables) or in

its entirety can be found online at:

http://www.neurology.org/about/about_the_journal#permissions

Reprints Information about ordering reprints can be found online:

http://n.neurology.org/subscribers/advertise

Neurology ® is the official journal of the American Academy of Neurology. Published continuously since 1951, it is now a weekly with 48 issues per year. Copyright © 2022 American Academy of Neurology. All rights reserved. Print ISSN: 0028-3878. Online ISSN: 1526-632X.

