

Clinical and radiographic resolution of multifocal brain abscesses secondary to *Fusobacterium*

Bhageeradh Mulpur, MD, Ibrahim Migdady, MD, and MaryAnn Mays, MD

Neurology® 2020;95:749-750. doi:10.1212/WNL.0000000000010732

Correspondence

Dr. Mulpur
mulpurb@ccf.org

Figure 1 MRI brain with and without contrast at initial presentation



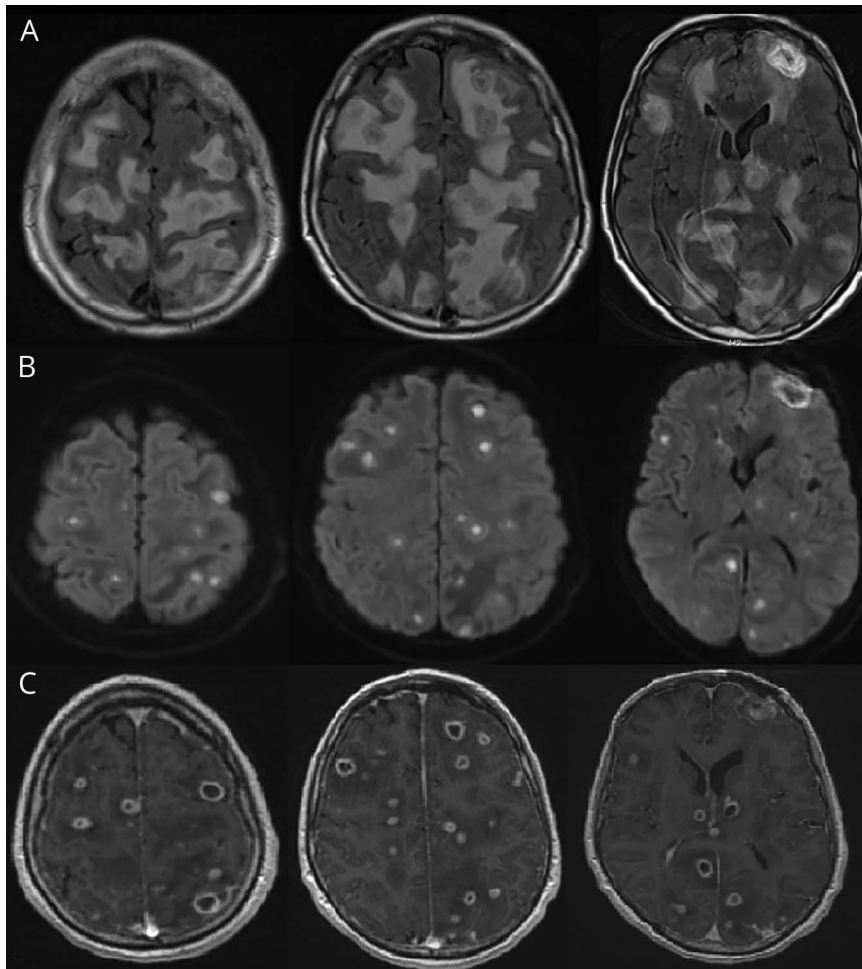

Fluid-attenuated inversion recovery (A), diffusion-weighted imaging (B), and T1+ gadolinium (C) images of lesions concerning for abscesses at initial presentation.

A 77-year-old immunocompetent man with progressive headache and confusion was admitted. MRI revealed numerous abscesses (figure 1). CSF revealed a white blood cell count of 1,250 cells/mm³ (65% neutrophils) and negative microbial cultures. Brain biopsy showed gliosis, but no organisms. The patient was discharged on vancomycin and ceftriaxone, but his encephalopathy worsened. Repeat brain biopsy sent for universal PCR revealed *Fusobacterium sp.* Antibiotics were changed to meropenem for 2 months. Four months later (figure 2), the patient returned to working

From the Department of Neurology, Neurological Institute, Cleveland Clinic Foundation, OH.

Go to [Neurology.org/N](https://www.neurology.org/N) for full disclosures. Funding information and disclosures deemed relevant by the authors, if any, are provided at the end of the article.

Copyright © 2020 American Academy of Neurology

Copyright © 2020 American Academy of Neurology. Unauthorized reproduction of this article is prohibited.

Figure 2 MRI brain with and without contrast at 4 months of follow-up



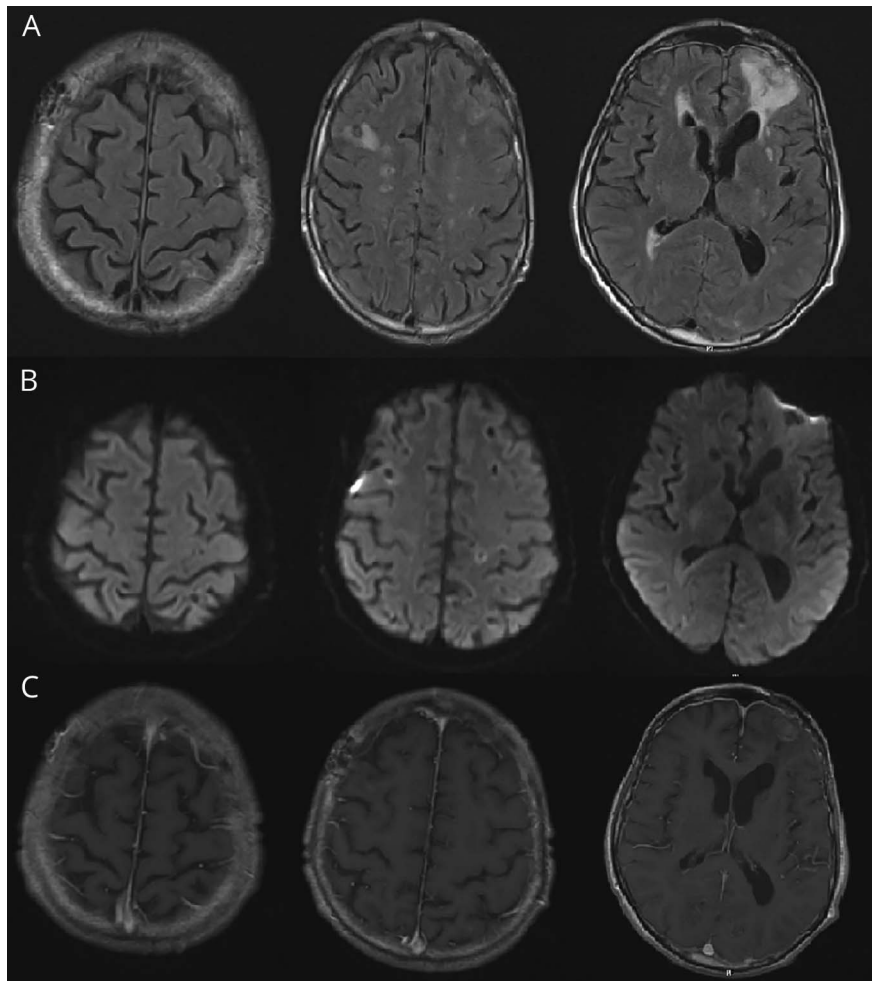

Fluid-attenuated inversion recovery (A), diffusion-weighted imaging (B), and T1+ gadolinium (C) images showing resolution at 4 months follow-up.

as an architect. Universal PCR is complex and expensive, but it may provide increased diagnostic utility in challenging cases.¹

Study funding

No study funding relevant to the manuscript.

Disclosures

The authors report no disclosures relevant to the manuscript. Go to Neurology.org/N for full disclosures.

Appendix Authors

Name	Location	Contribution
Bhageeradh Mulpur, MD	Cleveland Clinic Foundation, OH	Conceptualized the report, data acquisition, analyzed the data, interpreted the data, drafted the manuscript for intellectual content

Appendix (continued)

Name	Location	Contribution
Ibrahim Migdady, MD	Cleveland Clinic Foundation, OH	Analyzed the data, interpreted the data, revised the manuscript for intellectual content
MaryAnn Mays, MD	Cleveland Clinic Foundation, OH	Analyzed the data, interpreted the data, revised the manuscript for intellectual content

Reference

1. Direct detection of bacterial pathogens in brain abscesses by polymerase chain reaction amplification and sequencing of partial 16S ribosomal deoxyribonucleic acid fragments. *Neurosurgery* 2004;55:1154–1162.

Neurology[®]

Clinical and radiographic resolution of multifocal brain abscesses secondary to *Fusobacterium*

Bhageeradh Mulpur, Ibrahim Migdady and MaryAnn Mays
Neurology 2020;95;749-750 Published Online before print September 1, 2020
DOI 10.1212/WNL.0000000000010732

This information is current as of September 1, 2020

Updated Information & Services	including high resolution figures, can be found at: http://n.neurology.org/content/95/16/749.full
References	This article cites 1 articles, 0 of which you can access for free at: http://n.neurology.org/content/95/16/749.full#ref-list-1
Subspecialty Collections	This article, along with others on similar topics, appears in the following collection(s): Abscess http://n.neurology.org/cgi/collection/abscess Bacterial infections http://n.neurology.org/cgi/collection/bacterial_infections MRI http://n.neurology.org/cgi/collection/mri Post-infectious http://n.neurology.org/cgi/collection/postinfectious_
Permissions & Licensing	Information about reproducing this article in parts (figures, tables) or in its entirety can be found online at: http://www.neurology.org/about/about_the_journal#permissions
Reprints	Information about ordering reprints can be found online: http://n.neurology.org/subscribers/advertise

Neurology® is the official journal of the American Academy of Neurology. Published continuously since 1951, it is now a weekly with 48 issues per year. Copyright © 2020 American Academy of Neurology. All rights reserved. Print ISSN: 0028-3878. Online ISSN: 1526-632X.

