



TABLE OF CONTENTS

Volume 93, Number 15, October 8, 2019

Neurology.org/N

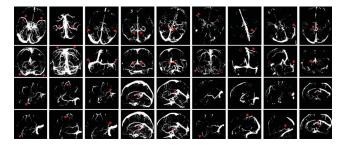

Cover Image

Examples of the presence of superficial middle cerebral vein (SMCV), vein of Trolard (VOT), vein of Labbé (VOL), basal vein of Rosenthal (BVR), and internal cerebral vein (ICV) in axial, coronal, and sagittal planes across the whole venous phase and examples of absent filling of SMCV, VOT, VOL, and BVR in the ischemic hemisphere across the whole venous phase in axial, coronal, and sagittal planes.

See page 662

In Focus

- 649 Spotlight on the October 8 issue
- 650 This Week's Neurology® Podcast

Special Editorial

Introducing the Associate Editors for Equity,
Diversity, and Inclusion: Aligning editorial leadership
with core values in Neurology®

R.H. Hamilton and H.E. Hinson

Editorials

- 653 Livin' on the edge: Risky behaviors and Parkinson disease: Genes, environment, or both?
 - R. Savica
- Ossing interval of natalizumab in MS: Do good things come to those who wait?

D.B. Clifford and K.L. Tyler

Articles: Short Format

Full articles at Neurology.org/N

657 Risky behaviors and Parkinson disease: A mendelian randomization study

S. Grover, C.M. Lill, M. Kasten, C. Klein, F. Del Greco M, and I.R. König

Seditorial, p. 653 Open Access Article

Ahead of Print Articles and Editorials

NPub.org/aheadofprint

Excessive daytime sleepiness and topographic expansion of Lewy pathology

R.D. Abbott, G.W. Ross, J.E. Duda, C. Shin, J.H. Uyehara-Lock, K.H. Masaki, L.J. Launer, L.R. White, C.M. Tanner, and H. Petrovitch

Fat oxidation is impaired during exercise in lipin-1 deficiency

D. Raaschou-Pedersen, K.L. Madsen, M.G. Stemmerik, A.-S.V. Eisum, V. Straub, and J. Vissing

660 Intrathecal IgM production is a strong risk factor for early conversion to multiple sclerosis

C. Pfuhl, U. Grittner, R.M. Gieß, M. Scheel, J.R. Behrens, L. Rasche, F.C. Pache, R. Wenzel, A.U. Brandt, J. Bellmann-Strobl, F. Paul, K. Ruprecht, and J. Oechtering

CME Course

Risk of natalizumab-associated PML in patients with MS is reduced with extended interval dosing

L.Z. Ryerson, J. Foley, I. Chang, I. Kister, G. Cutter, R.R. Metzger, J.D. Goldberg, X. Li, E. Riddle, K. Smirnakis, R. Kasliwal, Z. Ren, C. Hotermans, P.-R. Ho, and N. Campbell

- Seditorial, p. 655 Open Access Article Class of Evidence
- 662 Insufficient cerebral venous drainage predicts early edema in acute intracerebral hemorrhage

L. Chen, M. Xu, S. Yan, Z. Luo, L. Tong, and M. Lou

663 Low-dose ladostigil for mild cognitive impairment: A phase 2 placebo-controlled clinical trial

L.S. Schneider, Y. Geffen, J. Rabinowitz, R.G. Thomas, R. Schmidt, S. Ropele, and M. Weinstock, on behalf of the Ladostigil Study Group

Class of Evidence

Postictal serotonin levels are associated with peri-ictal apnea

A. Murugesan, M.R.S. Rani, L. Vilella, N. Lacuey, J.P. Hampson, C.L. Faingold, D. Friedman, O. Devinsky, R.K. Sainju, S. Schuele, B. Diehl, M. Nei, R.M. Harper, L.M. Bateman, G. Richerson, and S.D. Lhatoo

CME Course

What's Happening

- 665 What's happening in Neurology®
- 666 What's happening in Neurology® Genetics
- 667 What's happening in Innovations in Care Delivery

Views & Reviews

Navigating monoclonal antibody use in breastfeeding women: Do no harm or do little good?

S.C. LaHue, A.A. Gelfand, and R.M. Bove

Continued

Clinical/Scientific Notes

673 Alternating hemiplegia and paroxysmal torticollis caused by SCN4A mutation: A new phenotype?

B.C. Duan, L.-C. Wong, and W.-T. Lee

Resident & Fellow Section

675 Clinical Reasoning: A 55-year-old woman presenting with ataxia and numbness 1 year after ileum resection

V. Cassano, G. Spagni, and R. Iorio

e1495 Teaching NeuroImages: Failing to see blood on susceptibility-weighted imaging

E. Graham, S.G. Dua, S. Gaddikeri, and R.K. Garg

e1497 Teaching Video NeuroImages: Use your tuning fork to diagnose vertigo

M. Strupp and A. Zwergal

Video

Global Perspectives

680 The World Health Organization's Essential
Diagnostics List: Diagnostics for neurologic disorders

G. Waldrop, T.G. Goetz, O.K. Siddiqi, I.J. Koralnik, H. Shah, and K.T. Thakur

Podcast

Disputes & Debates: Editors' Choice

684 Editors' note: Circulating cortisol and cognitive and structural brain measures: The Framingham Heart Study

J. E. Siegler III and S. Galetta

Reader response: Circulating cortisol and cognitive and structural brain measures: The Framingham Heart Study

D. Jiménez-Pavón and A. Carbonell-Baeza

Reader response: Circulating cortisol and cognitive and structural brain measures: The Framingham Heart Study

B.J.A.P. Barbosa, J.N. de Souza-Talarico, R. Nitrini, and S.M.D. Brucki

Author response: Circulating cortisol and cognitive and structural brain measures: The Framingham Heart Study

J. Echouffo-Tcheugui, S.C. Conner, J.J. Himali, A.S. Beiser, and S. Seshadri

Reader response: Concussion serum biomarkers: A quest for the Holy Grail?

N.K. Sethi

687 Reader response: Clinical Reasoning: A case of bilateral orbital mass lesions presenting with acute monocular vision loss

A. Ganesh and S. Subramaniam

Corrections

- Out-of-pocket costs are on the rise for commonly prescribed neurologic medications
- The prevalence of MS in the United States: A population-based estimate using health claims data
- Epidemiology of NMOSD in Sweden from 1987 to 2013: A nationwide population-based study

Department

In the Next Issue of Neurology®

Share Your Artistic Expressions in Neurology 'Visions'

AAN members are urged to submit medically or scientifically related artistic images, such as photographs, photomicrographs, and paintings, to the "Visions" section of *Neurology*. These images are creative in nature, rather than the medically instructive images published in the NeuroImages section. The image or series of up to six images may be black and white or color and must fit into one published journal page. Accompanying description should be 100 words or less; the title should be a maximum of 96 characters including spaces and punctuation.

Please access the Author Center at NPub.org/authors for full submission information.



93 (15) Neurology 2019;93;e1495-688

This information is current as of January 1, 2019

Updated Information & including high resolution figures, can be found at:

Services http://n.neurology.org/content/93/15.full

Permissions & Licensing Information about reproducing this article in parts (figures, tables) or in its entirety can be

found online at:

http://www.neurology.org/about/about_the_journal#permissions

Reprints Information about ordering reprints can be found online:

http://n.neurology.org/subscribers/advertise

Neurology ® is the official journal of the American Academy of Neurology. Published continuously since 1951, it is now a weekly with 48 issues per year. Copyright . All rights reserved. Print ISSN: 0028-3878. Online ISSN: 1526-632X.

