

Teaching Video NeuroImages: Slow periodic myoclonus in subacute sclerosing panencephalitis and fulminant Wilson disease

Roger M. Meza, MD, Hans Schulz, MD, Juan Correa, MD, Mayra Rojas, MD, Vivek Lal, MD, and Alberto J. Espay, MD, MSc

Correspondence

Dr. Espay
alberto.espay@uc.edu

Neurology® 2019;93:e1410-e1411. doi:10.1212/WNL.0000000000008206

Figure Neuroimaging in case 2 (fulminant Wilson disease)



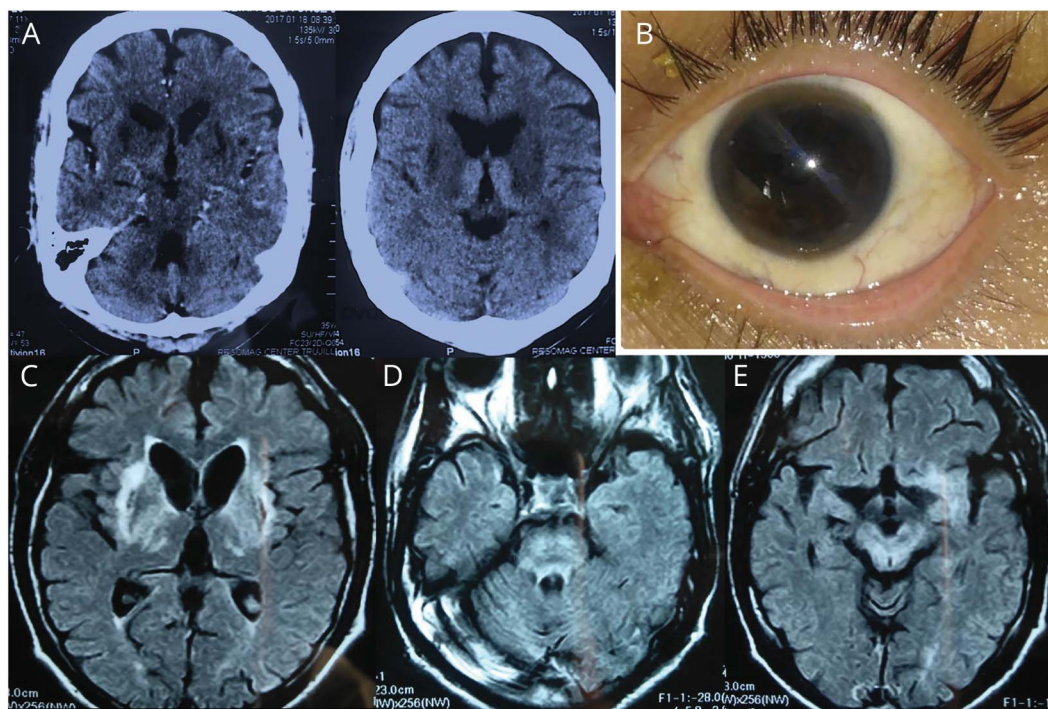

(A) Head CT shows hypodense putamen and hyperdense medial thalami. (B) Eyes with Kayser-Fleischer rings. Brown rings encircle the iris, due to corneal copper deposition. (C–E) Axial fluid-attenuated inversion recovery brain MRI demonstrates heterogeneous hyperintense signal in the ganglia (C), pons (D, “face of the panda cub”), and midbrain (E, “face of the giant panda”).

Slow periodic myoclonus is a well-recognized phenotype of fulminant subacute sclerosing panencephalitis (video 1).¹ This distinctive phenotype has not been previously recognized in another rapidly progressive disorder, fulminant Wilson disease. We documented slow periodic myoclonus in a 34-year-old Peruvian man who developed paranoid schizophrenia and, 6 months later, levodopa-unresponsive parkinsonism and falls, progressing into akinetic mutism (video 2). Prior to death, the diagnosis of Wilson disease was supported by ocular and neuroimaging features (figure), low ceruloplasmin (5.3 U/L), high urinary copper, and diffuse hepatopathy on echography. Slow periodic flexor myoclonus reflects cortical excitability and bears a poor prognosis.² The EEG correlates are generalized, high-amplitude, quasiperiodic complexes.

MORE ONLINE

→ Teaching slides

links.lww.com/WNL/A965

▶ Videos

From the Neurology Service (R.M.M., H.S., J.C., M.R.), Hospital Regional Docente de Trujillo, Peru; Postgraduate Institute of Medical Education and Research (V.L.), Chandigarh, India; and UC Gardner Neuroscience Institute and Gardner Family Center for Parkinson's Disease and Movement Disorders (A.J.E.), Department of Neurology, University of Cincinnati, OH. Go to Neurology.org/N for full disclosures. Funding information and disclosures deemed relevant by the authors, if any, are provided at the end of the article.

Author contributions

R.M. Meza drafted the manuscript and created the videotape. H. Schulz, J. Correa, and M. Rojas evaluated the patient with Wilson disease and participated in the review of the manuscript. V. Lal evaluated the patient with subacute sclerosing panencephalitis and participated in the review of the manuscript. A.J. Espay provided critical review of the cases and participated in the review of the manuscript.

Study funding

No targeted funding reported.

Disclosure

R.M. Meza, H. Schulz, J. Correa, M. Rojas, and V. Lal report no disclosures. A.J. Espay has received grant support from the

NIH, Great Lakes Neurotechnologies, and the Michael J Fox Foundation; personal compensation as a consultant/scientific advisory board member for AbbVie, TEVA, Impax, Acadia, Acorda, Cynapsus/Sunovion, Lundbeck, and USWorldMeds; publishing royalties from Lippincott Williams & Wilkins, Cambridge University Press, and Springer; and honoraria from AbbVie, UCB, USWorldMeds, Lundbeck, Acadia, the American Academy of Neurology, and the Movement Disorders Society. Go to Neurology.org/N for full disclosures.

References

1. Gagnon A, Bouchard RW. Fulminating adult-onset subacute sclerosing panencephalitis in a 49-year-old man. *Arch Neurol* 2003;60:1160–1161.
2. Oga T, Ikeda A, Nagamine T, et al. Implication of sensorimotor integration in the generation of periodic dystonic myoclonus in subacute sclerosing panencephalitis (SSPE). *Mov Disord* 2000;15:1173–1183.

Neurology®

**Teaching Video NeuroImages: Slow periodic myoclonus in subacute sclerosing
panencephalitis and fulminant Wilson disease**

Roger M. Meza, Hans Schulz, Juan Correa, et al.

Neurology 2019;93:e1410-e1411

DOI 10.1212/WNL.00000000000008206

This information is current as of September 30, 2019

Neurology® is the official journal of the American Academy of Neurology. Published continuously since 1951, it is now a weekly with 48 issues per year. Copyright © 2019 American Academy of Neurology. All rights reserved. Print ISSN: 0028-3878. Online ISSN: 1526-632X.



Updated Information & Services	including high resolution figures, can be found at: http://n.neurology.org/content/93/14/e1410.full
References	This article cites 2 articles, 0 of which you can access for free at: http://n.neurology.org/content/93/14/e1410.full#ref-list-1
Citations	This article has been cited by 2 HighWire-hosted articles: http://n.neurology.org/content/93/14/e1410.full##otherarticles
Subspecialty Collections	This article, along with others on similar topics, appears in the following collection(s): All Clinical Neurology http://n.neurology.org/cgi/collection/all_clinical_neurology All Cognitive Disorders/Dementia http://n.neurology.org/cgi/collection/all_cognitive_disorders_dementia All Medical/Systemic disease http://n.neurology.org/cgi/collection/all_medical_systemic_disease Metabolic disease (inherited) http://n.neurology.org/cgi/collection/metabolic_disease_inherited Myoclonus http://n.neurology.org/cgi/collection/myoclonus
Errata	An erratum has been published regarding this article. Please see next page or: /content/94/16/724.2.full.pdf
Permissions & Licensing	Information about reproducing this article in parts (figures, tables) or in its entirety can be found online at: http://www.neurology.org/about/about_the_journal#permissions
Reprints	Information about ordering reprints can be found online: http://n.neurology.org/subscribers/advertise

Neurology® is the official journal of the American Academy of Neurology. Published continuously since 1951, it is now a weekly with 48 issues per year. Copyright © 2019 American Academy of Neurology. All rights reserved. Print ISSN: 0028-3878. Online ISSN: 1526-632X.



Disputes & Debates: Editors' Choice

Steven Galetta, MD, FAAN, Section Editor

Editors' note: Insular and anterior cingulate cortex deep stimulation for central neuropathic pain: Disassembling the percept of pain

In the article “Insular and anterior cingulate cortex deep stimulation for central neuropathic pain: Disassembling the percept of pain,” Dr. Galhardoni et al. compared the analgesic effects of repetitive transcranial magnetic stimulation (rTMS) of the anterior cingulate cortex (ACC) or the posterior superior insula (PSI) against sham deep rTMS in 98 patients with central neuropathic pain (CNP) after stroke or spinal cord injury in a randomized, double-blinded, sham-controlled, 3-arm parallel study. They found that ACC- and PSI-rTMS were not different from sham-rTMS for pain relief despite a significant increase in heat thresholds after insular stimulation and anxiolytic effects after ACC-rTMS and concluded that different dimensions of pain can be modulated noninvasively by directly stimulating deeper structures without necessarily improving clinical pain. In response, Dr. Zugaib et al. point to their recent work suggesting that PSI-/ACC-rTMS involves more intense stimulation of superficial structures. They argue that the use of linear projection to estimate the stimulation targets—as was the case in the trial—does not correspond to the region of maximum-induced electrical field, which is more superficial, and therefore caution against interpreting the clinical findings as resulting from the stimulation of deep structures as opposed to a combination of stronger superficial and deeper stimulation. They suggest using electric field modeling to guide the coil positioning and adjustment of stimulation intensity. Responding to these comments, Dr. de Andrade et al. defend the precision of their approach, noting that in addition to linear projection-guided PSI stimulation providing antinociceptive effects in patients with CNP and healthy volunteers, direct cortical stimulation of the PSI during stereo-EEG in a previous study showed the same heat-pain changes as described by linear projection-target deep TMS. They also note that stimulation intensity was calculated using the tibialis anterior muscle as a parameter, represented medially in the primary motor cortex, suggesting that a measurable current was likely delivered to the PSI. They argue that computing electric fields would not solve the issue of stimulation intensity, and instead propose that future field models should account for the data from linear projection, validated against sham and active controls, in their algorithms. This exchange highlights the important points of debate in the field of rTMS regarding the most reliable means of targeting deeper structures in the brain, and conversely, identifying the responsible structural mediators of observed stimulation effects.

Aravind Ganesh, MD, DPhil, and Steven Galetta, MD
Neurology® 2020;94:720. doi:10.1212/WNL.0000000000009302

Reader response: Insular and anterior cingulate cortex deep stimulation for central neuropathic pain: Disassembling the percept of pain

João Zugaib (Ilhéus, Brazil), Janine R. Camatti (Santo André, Brazil), and Victor Hugo Souza (Espoo, Finland)
Neurology® 2020;94:720–721. doi:10.1212/WNL.0000000000009303

Galhardoni et al.¹ evaluated the effect of repetitive transcranial magnetic stimulation (rTMS) on the anterior cingulate cortex (ACC) and posterior superior insula (PSI) of patients with central

neuropathic pain (CNP). Multidimensional aspects of pain were evaluated with psychophysical tests, electrophysiologic recordings, and scales. rTMS in PSI increased the threshold for heat pain, whereas in ACC improved anxiety scores. It is plausible that the neuromodulation of these structures has a therapeutic potential for CNP.² On the other hand, we recently pointed out that rTMS over PSI and ACC involve greater stimulation of superficial rather than deeper structures.³ In addition, estimation of the stimulation targets was based on a linear projection from the center of the coil.⁴ Linear projection does not correspond to the region of maximum induced electric field on internally folded cortical structures, which is always on the more superficial tissue⁵; therefore, the clinical findings should not be regarded as the resultant of deep structures' stimulation instead of an ensemble of stronger spread superficial stimulation combined with deeper stimulation. Accordingly, electric field modeling may be used to guide the coil positioning and adjustment of stimulation intensity to achieve a significant pain relief. Certainly, there is great importance in the development of new therapeutic strategies for CNP.

1. Galhardoni R, Aparecida da Silva V, García-Larrea L, et al. Insular and anterior cingulate cortex deep stimulation for central neuropathic pain: Disassembling the percept of pain. *Neurology* 2019;92:e2165–e2175.
2. Peyron R, Fauchon C. The posterior insular-opercular cortex: an access to the brain networks of thermosensory and nociceptive processes? *Neurosci Lett* 2019;702:34–39.
3. Zugaib J, Souza VH. Transcranial magnetic stimulation for neuromodulation of the operculo-insular cortex in humans. *J Physiol* 2019; 597:677–678.
4. Hagiwara K, Isnard J, Peyron R, Garcia-Larrea L. Theta-burst-induced seizures reported by Lenoir et al: anterior or posterior insular seizures? *Brain Stimul* 2019;12:200–201.
5. Deng ZD, Lisanby SH, Peterchev AV. Electric field depth-focality tradeoff in transcranial magnetic stimulation: simulation comparison of 50 coil designs. *Brain Stimul* 2013;6:1–13.

Copyright © 2020 American Academy of Neurology

Author response: Insular and anterior cingulate cortex deep stimulation for central neuropathic pain: Disassembling the percept of pain

Daniel Ciampi de Andrade (São Paulo, Brazil), Ricardo Galhardoni (São Paulo, Brazil), Valquíria Aparecida da Silva (São Paulo, Brazil), Luís García-Larrea (Lyon, France), Camila Dale (São Paulo, Brazil), Abrahão F. Baptista (Santo André, Brazil), Luciana Mendonça Barbosa (São Paulo, Brazil), Luciana Mendes Bahia Menezes (São Paulo, Brazil), Sílvia R.D.T. de Siqueira (São Paulo, Brazil), Fernanda Valério (São Paulo, Brazil), Jefferson Rosi (São Paulo, Brazil), Antonia Lilian de Lima Rodrigues (São Paulo, Brazil), Diego Toledo Reis Mendes Fernandes (São Paulo, Brazil), Priscila Mara Lorencini Selingardi (São Paulo, Brazil), Marco Antônio Marcolin (São Paulo, Brazil), Fábio Luís de Souza Duran (São Paulo, Brazil), Carla Rachel Ono (São Paulo, Brazil), Leandro Tavares Lucato (São Paulo, Brazil), Ana Mércia B. L. Fernandes (São Paulo, Brazil), Fábio E. F. da Silva (São Paulo, Brazil), Lin T. Yeng (São Paulo, Brazil), André R. Brunoni (São Paulo, Brazil), Carlos A. Buchpiguel (São Paulo, Brazil), and Manoel J. Teixeira (São Paulo, Brazil)
Neurology® 2020;94:721–722. doi:10.1212/WNL.0000000000009304

We thank Dr. Zugaib et al. for the interest in our work.¹ It has been suggested that modeling electric fields within the deep cortical structures would provide more reliable, target-effect conclusions. So far, the use of linear projection to target¹ the posterior superior insula (PSI) has provided antinociceptive effects as measured by increases in the heat-pain threshold in patients with central pain² and in healthy volunteers.^{3o} Importantly, in a unique study,⁴ direct cortical stimulation of the PSI during stereo-EEG showed exactly⁴ the same heat-pain changes described by the linear projection-targeted deep transcranial magnetic stimulation (TMS). Taken together, these are very strong arguments for the precision of such an approach. In addition, in the setups cited above, stimulation intensity was calculated using the anterior tibialis muscle as a parameter (with the leg representation buried medially within the primary motor cortex), which attests that a measurable amount of induced electric current was indeed delivered to the PSI. As pointed out by Zugaib and Souza,⁵ computing electric field would not solve the issue of intensity of stimulation. Because the linear projection-based deep TMS approach proved itself accurate on

psychophysical terms, we propose a pragmatic “reverse-modeling” perspective that future electric-field models should take into account the data from linear projection in their algorithms because they have been validated against sham and active controls and provided information on the intensity of stimulation all at once.

1. Ciampi de Andrade D, Galhardoni R, Pinto LF, et al. Into the island: a new technique of non-invasive cortical stimulation of the insula. *Neurophysiol Clin* 2012;42:363–368.
2. Galhardoni R, Aparecida da Silva V, Garcia-Larrea L, et al. Insular and anterior cingulate cortex deep stimulation for central neuropathic pain: Disassembling the percept of pain. *Neurology* 2019;92:e2165–e2175.
3. Lenoir C, Algoet M, Mouraux A. Deep continuous theta burst stimulation of the operculo-insular cortex selectively affects A δ -fibre heat pain. *J Physiol* 2018;596:4767–4787.
4. Denis DJ, Marouf R, Rainville P, Bouthillier A, Nguyen DK. Effects of insular stimulation on thermal nociception. *Eur J Pain* 2016;20:800–810.
5. Zugaib J, Souza VH. Transcranial magnetic stimulation for neuromodulation of the operculo-insular cortex in humans. *J Physiol* 2019;597:677–678.

Copyright © 2020 American Academy of Neurology

Editors’ note: Clinical manifestations of homozygote allele carriers in Huntington disease

In the article “Clinical manifestations of homozygote allele carriers in Huntington disease”, Dr. Cubo et al. examined the phenotypic differences between patients who were homozygous for Huntington disease (HD)—with both alleles carrying ≥ 36 CAG repeats—and those who were heterozygous with only one allele carrying such repeats, in 10,921 participants with HD in an international, longitudinal, case-control study (European Huntington’s Disease Network Registry database). They found that homozygotes were infrequent (0.3%) and that the age at onset, HD phenotype, and disease progression did not differ significantly between homozygotes and heterozygotes. In response, Dr. Da Prat et al. noted a previous study that reported a more severe and rapid progression in homozygotes. They suggest using the term biallelic HD to refer to these patients to acknowledge the differences in the number of repeats that may exist between the 2 expanded alleles and cite a previous abstract from their group that also reported no differences in age at onset, cognition, motor capabilities, or disease evolution between a small sample of 7 patients with biallelic HD and heterozygous patients. Responding to these comments, Drs. Ramos-Arroyo and Cubo highlighted the potential drawbacks of using the term biallelic HD, noting the differences between patients with 2 expanded alleles carrying ≥ 36 CAG repeats vs those with one intermediate allele (27–35 repeats) who may have later-onset disease (both groups are combined under the biallelic definition), and noting the exclusion of compound heterozygotes with 2 nonfully penetrant repeat expansions from the conventional biallelic definition. They argue that these issues lead to imprecise categorization of patients with HD and potential noise in the analysis of clinical effects. This exchange illustrates the potential challenges that can arise in the interpretation of genotypic-phenotypic correlation studies from the use of what may appear at the first glance to be superficially discrepant definitions.

Aravind Ganesh, MD, DPhil, and Steven Galetta, MD
Neurology® 2020;94:722. doi:10.1212/WNL.00000000000009305

Reader response: Clinical manifestations of homozygote allele carriers in Huntington disease

Gustavo Da Prat (Buenos Aires), Jose Luis Etcheverry (Buenos Aires), Martin Cesarini (Buenos Aires), and Emilia Gatto (Buenos Aires)
Neurology® 2020;94:723. doi:10.1212/WNL.0000000000009307

We read with interest the article by Cubo et al.¹ Patients with homozygous Huntington disease (HD) are rare—considering a patient as homozygous when presenting with repetitions greater than 36 in both alleles. Differences in age at onset, clinical characteristics, and evolution have been hypothesized because the gain function of the mutation is due to both alleles. Nevertheless, it has been shown that these patients have a similar clinical evolution. However, a very early study conducted by Squitieri et al.² reported a more severe and rapid progression in homozygotes.

The term biallelic HD (B-HD) was introduced to describe those individuals with 1 mutated allele (≥ 40 CAG repeats) and one with ≥ 27 CAG repeats to differentiate them from individuals with 2 identical CAG repeats (true homozygous) or 1 fully expanded heterozygous (≥ 40 CAG repeats) allele. For this reason, we suggest the categorization of B-HD instead of “homozygous,” as a more appropriate nomenclature.³

In our database, we identified 7 patients with B-HD among 150 patients with HD from June 2003 to May 2019. Coinciding with Cubo et al.,¹ we found no differences regarding the age at onset, cognition, motor capabilities, or disease evolution in patients with B-HD compared with the heterozygous patients with HD.⁴

1. Cubo E, Martinez-Horta SI, Santalo FS, et al. Clinical manifestations of homozygote allele carriers in Huntington disease. *Neurology* 2019;92:e2101–e2108.
2. Squitieri F, Gellera C, Cannella M, et al. Homozygosity for CAG mutation in Huntington disease is associated with a more severe clinical course. *Brain* 2003;126:946–955.
3. Uhlmann WR, Peñaherrera MS, Robinson WP, Milunsky JM, Nicholson JM, Albin RL. Biallelic mutations in huntington disease: a new case with just one affected parent, review of the literature and terminology. *Am J Med Genet A* 2015;167A:1152–1160.
4. Cesarini M, Parisi V, Persi G, et al. A retrospective analysis of clinical forms and age of onset of biallelic Huntington disease patients from an Argentinean Center [abstract]. *Mov Disord* 2017;32. Available at: [mmsabstracts.org/abstract/a-retrospective-analysis-of-clinical-forms-and-age-of-onset-of-biallelic-huntington-disease-patients-from-an-argentinean-center/](https://www.ncbi.nlm.nih.gov/pubmed/29111111). Accessed May 3, 2019.

Copyright © 2020 American Academy of Neurology

Author response: Clinical manifestations of homozygote allele carriers in Huntington disease

Maria A. Ramos-Arroyo (Pamplona, Spain) and Esther Cubo (Burgos, Spain)
Neurology® 2020;94:723–724. doi:10.1212/WNL.0000000000009308

We appreciate the comments of Da Prat et al. comparing the results of our study¹ with their conclusions on the assessment of additional cases with 2 expanded HTT gene copies.²

Regarding terminology, we agree that “biallelic HD/mutations/expansions” might be an alternative term for the carriers of 2 expanded HTT alleles. By definition, biallelic carriers have a mutation in both maternal and paternal gene copies. For Huntington disease (HD), it could, therefore, include homozygotes for a particular CAG expansion and compound heterozygotes, carrying 2 different pathogenic alleles.

However, the term biallelic HD, as defined by Da Prat et al., presents, in our opinion, some major drawbacks. First, it is not useful in the analysis of genotype/phenotype relationships of the carriers

Author disclosures are available upon request (journal@neurology.org).

with 1 and 2 expanded (≤ 36 CAGs) HTT copies (homozygotes and compound heterozygotes), as in our study.¹ Second, sequences of 27–35 CAG repeats are considered mutated/expanded alleles. We and others have observed that intermediate alleles (IAs) might confer late-onset abnormal motor and/or cognitive phenotype.³ However, at present, IAs are considered unstable but are seen as non-HD-causing alleles.⁴ Thus, their inclusion in the mutation range of the HTT gene seems premature and confusing. Third, the term excludes the compound heterozygotes in patients with HD carrying 2 nonfully penetrant CAG repeats.

In conclusion, we think that the term biallelic mutations leads to imprecision in grouping and categorization of patients with HD, adding “noise” to the analysis of their clinical effects. In fact, it has not been previously used in other diseases caused by repeat expansion mutations.

1. Cubo E, Martinez-Horta SI, Santalo FS, et al. Clinical manifestations of homozygote allele carriers in Huntington disease. *Neurology* 2019;92:e2101–e2108.
2. Cesarini M, Parisi V, Persi G, et al. A retrospective analysis of clinical forms and age of onset of biallelic Huntington disease patients from an Argentinean Center. *Mov Disord* 2017;32(suppl 2). Abstract.
3. Cubo E, Ramos-Arroyo MA, Martinez-Horta S, et al. Clinical manifestations of intermediate allele carriers in Huntington disease. *Neurology* 2016;87:571–578.
4. Caron NS, Wright GEB, Hayden MR. Huntington disease. In: Adam MP, Ardinger HH, Pagon RA, et al, editors. *GeneReview*[®] [Internet]. Seattle: University of Washington; 1993:1993–2019. Updated 2018 Jul 5.

Copyright © 2020 American Academy of Neurology

CORRECTIONS

Myasthenic crisis demanding mechanical ventilation: A multicenter analysis of 250 cases

Neurology[®] 2020;94:724. doi:10.1212/WNL.0000000000009262

In the Clinical/Scientific Note “Myasthenic crisis demanding mechanical ventilation: A multicenter analysis of 250 cases” by Neumann et al.,¹ Dr. Schneider’s first name should be listed as Hauke. The authors regret the error.

Reference

1. Neumann B, Angstwurm K, Mergenthaler P, et al. Myasthenic crisis demanding mechanical ventilation: a multicenter analysis of 250 cases. *Neurology* 2020;94:e299–e313.

Teaching Video NeuroImages: Slow periodic myoclonus in subacute sclerosing panencephalitis and fulminant Wilson disease

Neurology[®] 2020;94:724. doi:10.1212/WNL.0000000000009393

In the article “Teaching Video NeuroImages: Slow periodic myoclonus in subacute sclerosing panencephalitis and fulminant Wilson disease” by Meza et al.,¹ the videos should be swapped so that the first video corresponds with the second legend and vice versa. The authors regret the errors.

Reference

1. Meza RM, Schulz H, Correa J, et al. Teaching Video NeuroImages: Slow periodic myoclonus in subacute sclerosing panencephalitis and fulminant Wilson disease. *Neurology* 2019;93:e1410–e1411.

Author disclosures are available upon request (journal@neurology.org).