

Select figures listed on the Table of Contents only appear within the full-length articles online.

## In Focus

853 **Spotlight on the November 6 issue**

854 **This Week's *Neurology*® Podcast**

## Special Editorial

855 **Preprints and the implications for subsequent peer review and publishing**

R.A. Gross

## Editorial

857 **Reduced risk of dementia among patients with atrial fibrillation receiving oral anticoagulants**

L.A. Sposato and L.Y. Chen

## Articles: Short Format

Full articles at Neurology.org/N

859 **Atrial fibrillation, antithrombotic treatment, and cognitive aging: A population-based study**

M. Ding, L. Fratiglioni, K. Johnell, G. Santoni, J. Fastbom, P. Ljungman, A. Marengoni, and C. Qiu

Open Access Article  Editorial, p. 857

860 **Racial differences in recurrent ischemic stroke risk and recurrent stroke case fatality**

K. C. Albright, L. Huang, J. Blackburn, G. Howard, M. Mullen, V. Bittner, P. Muntner, and V. Howard

861 **Outcomes after ischemic stroke caused by intracranial atherosclerosis vs dissection**

J. Shin, J.-W. Chung, M.S. Park, H. Lee, J. Cha, W.-K. Seo, G.-M. Kim, and O.Y. Bang

862 **Middle cerebral artery geometric features are associated with plaque distribution and stroke**

Y.-N. Yu, M.-L. Li, Y.-Y. Xu, Y. Meng, H. Trieu, J.P. Villablanca, S. Gao, F. Feng, D.S. Liebeskind, and W.-H. Xu

863 **Congenital myasthenic syndromes in adult neurology clinic: A long road to diagnosis and therapy**

J.C. Kao, M. Milone, D. Selcen, X.-M. Shen, A.G. Engel, and T. Liewluck

864 **Use of newer disease-modifying therapies in pediatric multiple sclerosis in the US**

K.M. Krysko, J. Graves, M. Rensel, B. Weinstock-Guttman, G. Aaen, L. Benson, T. Chitnis, M. Gorman, M. Goyal, L. Krupp, T. Lotze, S. Mar, M. Rodriguez, J. Rose, M. Waltz, T.C. Casper, and E. Waubant, on behalf of the US Network of Pediatric MS Centers

 CME Course  Podcast

865 **Risk factors of hippocampal sclerosis in the oldest old: The 90+ Study**

T. Trieu, S.A. Sajjadi, C.H. Kawas, P.T. Nelson, and M.M. Corrada

866 **Golgin A4 in CSF and granulovacuolar degenerations of patients with Alzheimer disease**

F. Kork, J. Jankowski, A. Goswami, J. Weis, G. Brook, A. Yamoah, J. Anink, E. Aronica, S. Fritz, C. Huck, C. Schipke, O. Peters, M. Tepel, H. Noels, and V. Jankowski

 Class of Evidence

867 **Regional amyloid accumulation and cognitive decline in initially amyloid-negative adults**

M.E. Farrell, X. Chen, M.M. Rundle, M.Y. Chan, G.S. Wig, and D.C. Park

 CME Course  Open Access Article

- 868 **Generalized polyspike train: An EEG biomarker of drug-resistant idiopathic generalized epilepsy**  
Y. Sun, U. Seneviratne, P. Perucca, Z. Chen, M.K. Tan, T.J. O'Brien, W. D'Souza, and P. Kwan

### What's Happening

- 869 **What's happening in *Neurology*<sup>®</sup>**  
870 **What's happening in Innovations in Care Delivery**

### Views & Reviews

- 871 **Clinical correlates of quantitative EEG in Parkinson disease: A systematic review**  
V.J. Geraedts, L.I. Boon, J. Marinus, A.A. Gouw, J.J. van Hilten, C.J. Stam, M.R. Tannemaat, and M.F. Contarino

### Clinical/Scientific Notes

- 884 **Neuronal intranuclear inclusion disease showing intranuclear inclusions in renal biopsy 12 years earlier**  
M. Motoki, H. Nakajima, T. Sato, M. Tada, A. Kakita, and S. Arawaka

### Reflections: Neurology and the Humanities

- 887 **Four poems**  
E.R. Wolpow  
[Audio](#)

### NeuroImages

- 889 **Intrasellar herniation: A newly described variant of downward central herniation**  
F.T. Pacheco, K. Nael, and P.S. Pawha

### Resident & Fellow Section

- 891 **Clinical Reasoning: A 22-year-old man presenting with headache and right leg jerks**  
A.J. Schupper, K. McGehrin, J. Ravits, and D. Lee  
[Video](#)
- e1831 **Pearls & Oysters: Windmill nystagmus in paraneoplastic cerebellar degeneration**  
S.-U. Lee, H.-J. Kim, S.-W. Oh, E.Y. Song, J.-Y. Choi, and J.-S. Kim  
[Video](#)
- e1834 **Teaching NeuroImages: Morphology of lumbosacral dorsal root ganglia and plexus in hereditary transthyretin amyloidosis**  
T. Masuda, M. Ueda, M. Kitajima, K. Morita, Y. Misumi, T. Yamashita, K. Obayashi, Y. Yamashita, and Y. Ando
- e1836 **Teaching Video NeuroImages: Ictal vomiting in a child**  
G. Aungaroon and M. Vawter-Lee  
[Video](#)

### Disputes & Debates: Editors' Choice

- 896 **Editors' note: Teaching Video NeuroImages: Pulsatile proptosis and wall-eyed bilateral internuclear ophthalmoplegia**  
C. Karam and S. Galetta
- 896 **Reader response: Teaching Video NeuroImages: Pulsatile proptosis and wall-eyed bilateral internuclear ophthalmoplegia**  
T.-K. Lee, E.-S. Lee, S.-H. Lee, and J.-S. Kim
- 897 **Author response: Teaching Video NeuroImages: Pulsatile proptosis and wall-eyed bilateral internuclear ophthalmoplegia**  
E. Papageorgiou, E.E. Tsironi, S. Androudi, and P. Koltsidopoulos
- 898 **Editors' note: Usefulness of ADAMTS13 to predict response to recanalization therapies in acute ischemic stroke**  
C. Karam and S. Galetta
- 898 **Reader response: Usefulness of ADAMTS13 to predict response to recanalization therapies in acute ischemic stroke**  
M. Gavriilaki, I. Sakellari, and V. Kimiskidis
- 899 **Author response: Usefulness of ADAMTS13 to predict response to recanalization therapies in acute ischemic stroke**  
A. Bustamante and J. Montaner

### Correction

- 900 **Teaching Video NeuroImages: Pulsatile proptosis and wall-eyed bilateral internuclear ophthalmoplegia**

### Department

In the Next Issue of *Neurology*<sup>®</sup>



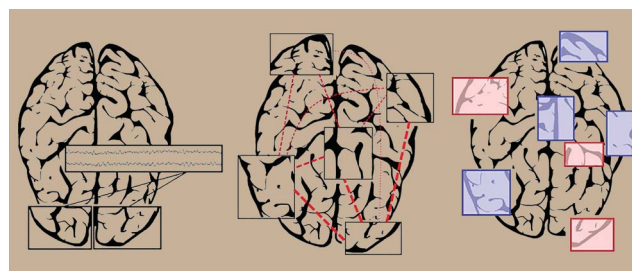

- [Cover image](#)  
Principles of quantitative EEG analyses in a patient with Parkinson disease: spectral, connectivity, and network. Colorized by Cindy Abair, *Neurology* Senior Graphics Editor.  
[See page 871](#)

# Neurology®

91 (19)

*Neurology* 2018;91:e1770-900

**This information is current as of January 1, 2018**

**Updated Information & Services**

including high resolution figures, can be found at:  
<http://n.neurology.org/content/91/19.full>

**Permissions & Licensing**

Information about reproducing this article in parts (figures, tables) or in its entirety can be found online at:  
[http://www.neurology.org/about/about\\_the\\_journal#permissions](http://www.neurology.org/about/about_the_journal#permissions)

**Reprints**

Information about ordering reprints can be found online:  
<http://n.neurology.org/subscribers/advertise>

*Neurology*® is the official journal of the American Academy of Neurology. Published continuously since 1951, it is now a weekly with 48 issues per year. Copyright . All rights reserved. Print ISSN: 0028-3878. Online ISSN: 1526-632X.

