

Teaching NeuroImages: Coats disease revealing facioscapulohumeral muscular dystrophy

Paulo Victor Sgobbi de Souza, MD
Wladimir Bocca Vieira de Rezende Pinto, MD
Gabriel Novaes de Rezende Batistella, MD
Renan Braido Dias, MD
Acary Souza Bulle Oliveira, MD, PhD

Correspondence to
Dr. Pinto:
wladimirbvpinto@gmail.com

Download teaching slides:
Neurology.org

A 21-year-old Brazilian woman presented with mild facial muscle weakness, scapular winging and an asymmetric shoulder girdle, and peroneal weakness. Medical history disclosed mildly symptomatic Coats disease (CD) (figure). Muscle MRI studies were highly suggestive of facioscapulohumeral muscular dystrophy type 1 (FSHD1) (figure) and genetic testing confirmed this diagnosis.

FSHD1 represents an autosomal dominant muscular dystrophy with typical muscle MRI patterns associated with extramuscular manifestations, including sensorineural deafness and complex retinal vasculopathy with telangiectasis, such as CD.¹ CD may be a presenting feature of FSHD1 with high risk of exudative retinal detachment, retinal microaneurysm formation, and peripheral retinal telangiectasis.²

AUTHOR CONTRIBUTIONS

P.V.S. Souza: case report project: conception, organization, execution; manuscript: writing of the first draft. W.B.V.R. Pinto: case

report project: conception, organization, execution; manuscript: writing of the first draft. G.N.R. Batistella: case report project: execution; manuscript: writing of the first draft. R.B. Dias: case report project: execution; manuscript: writing of the first draft. A.S.B. Oliveira: manuscript: review and critique.

STUDY FUNDING

No targeted funding reported.

DISCLOSURE

The authors report no disclosures relevant to the manuscript. Go to Neurology.org for full disclosures.

REFERENCES

1. Leung DG, Carrino JA, Wagner KR, Jacobs MA. Whole-body magnetic resonance imaging evaluation of facioscapulohumeral muscular dystrophy. *Muscle Nerve* 2015;52:512–520.
2. Statland JM, Sacconi S, Farmakidis C, Donlin-Smith CM, Chung M, Tawil R. Coats syndrome in facioscapulohumeral dystrophy type 1: frequency and D4Z4 contraction size. *Neurology* 2013;80:1247–1250.

Figure Fundusoscopic evaluation and muscle MRI studies in facioscapulohumeral muscular dystrophy



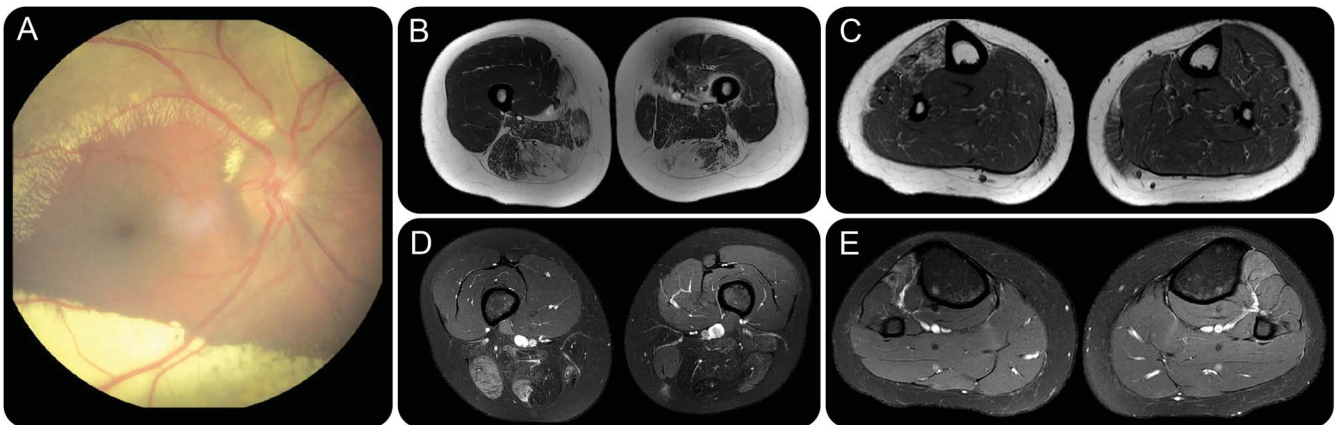

(A) Funduscopy analysis showing retinal atrophy and massive exudate deposition in peripheral retina. Axial muscle MRI disclosing fatty replacement in posterior thigh muscles (semimembranosus and semitendinosus) and in right anterior tibial compartment in T1-weighted sequences (B, C) and T2-weighted sequences with fat suppression (D, E).

Neurology®

Teaching *NeuroImages*: Coats disease revealing facioscapulohumeral muscular dystrophy

Paulo Victor Sgobbi de Souza, Wladimir Bocca Vieira de Rezende Pinto, Gabriel Novaes de Rezende Batistella, et al.

Neurology 2016;87:e39

DOI 10.1212/WNL.0000000000002899

This information is current as of July 25, 2016

Updated Information & Services	including high resolution figures, can be found at: http://n.neurology.org/content/87/4/e39.full
Supplementary Material	Supplementary material can be found at: http://n.neurology.org/content/suppl/2016/07/24/WNL.0000000000002899.DC1
References	This article cites 2 articles, 1 of which you can access for free at: http://n.neurology.org/content/87/4/e39.full#ref-list-1
Subspecialty Collections	This article, along with others on similar topics, appears in the following collection(s): MRI http://n.neurology.org/cgi/collection/mri Muscle disease http://n.neurology.org/cgi/collection/muscle_disease Retina http://n.neurology.org/cgi/collection/retina
Permissions & Licensing	Information about reproducing this article in parts (figures, tables) or in its entirety can be found online at: http://www.neurology.org/about/about_the_journal#permissions
Reprints	Information about ordering reprints can be found online: http://n.neurology.org/subscribers/advertise

Neurology® is the official journal of the American Academy of Neurology. Published continuously since 1951, it is now a weekly with 48 issues per year. Copyright © 2016 American Academy of Neurology. All rights reserved. Print ISSN: 0028-3878. Online ISSN: 1526-632X.

