

# Neurology<sup>®</sup>

## Table of Contents

Volume 87, Number 2, July 12, 2016

Neurology.org

THE MOST WIDELY READ AND HIGHLY CITED PEER-REVIEWED  
NEUROLOGY JOURNAL



### IN FOCUS

- 123 Spotlight on the July 12 Issue  
147 This Week's Neurology<sup>®</sup> Podcast

### EDITORIALS

- 124 Is my MS patient failing treatment?  
*H. Butzkueven and P.A. Calabresi*
- 126 The early neurologic signs and symptoms of HIV infection  
*J.T. Becker*
- 128 Progression and biomarkers for Parkinson disease:  
Merging motor with nonmotor symptoms  
*K.R. Chaudhuri*
- 130 Epilepsy and autism spectrum disorders: Relatively related  
*R.C. Scott and R. Tuchman*
- 132 IV thrombolysis for acute ischemic stroke: Is there  
a paradigm shift on the horizon?  
*K.M. Barrett and R.F. Gottesman*

### ARTICLES

- 134 Assessing response to interferon- $\beta$  in a multicenter dataset  
of patients with MS  
*M.P. Sormani, C. Gasperini, M. Romeo, J. Rio,  
M. Calabrese, E. Cocco, C. Enzinger, F. Fazekas,  
M. Filippi, A. Gallo, L. Kappos, M.G. Marrosu, V. Martinelli,  
L. Prosperini, M.A. Rocca, A. Rovira, T. Sprenger,  
M.L. Stromillo, G. Tedeschi, M. Tintorè, C. Tortorella,  
M. Trojano, X. Montalban, C. Pozzilli, G. Comi, and  
N. De Stefano, on behalf of the MAGNIMS study group*  
**Editorial, p. 124**
- 141 Reduced inflammation in relapsing-remitting multiple  
sclerosis after therapy switch to rituximab  
*P. de Flon, M. Gunnarsson, K. Laurell, L. Söderström,  
R. Birgander, T. Lindqvist, W. Krauss, A. Dring, J. Bergman,  
P. Sundström, and A. Svenningsson*
- 148 Neurologic signs and symptoms frequently manifest in  
acute HIV infection  
*J. Hellmuth, J.L.K. Fletcher, V. Valcour, E. Kroon,  
J. Ananworanich, J. Intasan, S. Lerdlum, J. Narvid,  
M. Pothisri, I. Allen, S.J. Krebs, B. Slike, P. Prueksakaew,  
L.L. Jagodzinski, S. Puttamaswin, N. Phanuphak, and  
S. Spudich, on behalf of the SEARCH 010/RV254 Study  
Group*  
 **Editorial, p. 126**

- 155 Small fiber neuropathy is a common feature of  
Ehlers-Danlos syndromes  
*D. Cazzato, M. Castori, R. Lombardi, F. Caravello,  
E.D. Bella, A. Petrucci, P. Grammatico, C. Dordoni,  
M. Colombi, and G. Lauria*
- 160 Disease burden and functional outcomes in congenital  
myotonic dystrophy: A cross-sectional study  
*N.E. Johnson, R. Butterfield, K. Berggren, M. Hung,  
W. Chen, D. DiBella, M. Dixon, H. Hayes, E. Pucillo,  
J. Bounsanga, C. Heatwole, and C. Campbell*
- 168 Monitoring of 30 marker candidates in early Parkinson  
disease as progression markers  
*B. Mollenhauer, J. Zimmermann, F. Sixel-Döring,  
N.K. Focke, T. Wicke, J. Ebentheuer, M. Schaumburg,  
E. Lang, E. Trautmann, H. Zetterberg, P. Taylor,  
T. Friede, and C. Trenkwalder, on behalf of the DeNoPa  
Study Group*  
**Editorial, p. 128**
- 178 Cholinergic and perfusion brain networks in Parkinson  
disease dementia  
*S.J. Colloby, I.G. McKeith, D.J. Burn, D.J. Wyper,  
J.T. O'Brien, and J.-P. Taylor*  
**OPEN**
- 186 Uniparental disomy of chromosome 16 unmasks  
recessive mutations of FA2H/SPG35 in 4 families  
*A.S. Soehn, T.W. Rattay, S. Beck-Wödl, K. Schäferhoff,  
D. Monk, M. Döbler-Neumann, K. Hörtnagel, A. Schlüter,  
M. Ruiz, A. Pujol, S. Züchner, O. Riess, R. Schüle, P. Bauer,  
and L. Schöls*
- 192 Autism and epilepsy: A population-based nationwide  
cohort study  
*H.E.K. Sundelin, H. Larsson, P. Lichtenstein,  
C. Almqvist, C.M. Hultman, T. Tomson, and  
J.F. Ludvigsson*  
 **Editorial, p. 130**
- 198 Early diffusion evidence of retrograde transsynaptic  
degeneration in the human visual system  
*K.R. Patel, L.E. Ramsey, N.V. Metcalf, G.L. Shulman, and  
M. Corbetta*
- 206 Improved in-hospital outcomes and care for patients in  
stroke research: An observational study  
*T. Purvis, K. Hill, M. Kilkenny, N. Andrew, and  
D. Cadilhac*

CONTINUED

# Neurology<sup>®</sup>

## Table of Contents

*continued*



### VIEWS & REVIEWS

214 And why not thrombolysis in the ambulance (at least for some)?

*G. Rosenberg and I. Steiner*

Editorial, p. 132

220 Trigeminal neuralgia: New classification and diagnostic grading for practice and research

*G. Cruccu, N.B. Finnerup, T.S. Jensen, J. Scholz, M. Sindou, P. Svensson, R.-D. Treede, J.M. Zakrzewska, and T. Nurmikko*

**OPEN**

### CLINICAL/SCIENTIFIC NOTES

229 Inflammatory demyelination without astrocyte loss in MOG antibody-positive NMOSD

*J.J. Wang, Z. Jaunmuktane, C. Mummery, S. Brandner, S. Leary, and S.A. Trip*

### REFLECTIONS: NEUROLOGY AND THE HUMANITIES

232 One Little Mind, Our Lie, Dr. Lie

*M.S. Smith*

### NEUROIMAGES

234 MR neurography of a vagal neuropathy

*E. Ventura, C. Manno, C. Gobbi, V.A. Vitale, and A. Cianfoni*

### VIDEO NEUROIMAGES

236 Rupture of vertebral artery dissection aneurysm during 3D DSA

*D. Xu, C. Wang, C. Zhang, S. Xiang, and X. Xie*



### RESIDENT & FELLOW SECTION

e11 Clinical Reasoning: A tale of a hypotonic infant

*F. Al-Ghamdi and P.S. Ghosh*

e17 Teaching NeuroImages: Eagle syndrome: Cerebrovascular complications

*T. Kavi and S. Lahiri*

e18 Teaching NeuroImages: Medullary lesions causing dysphagia in Leigh/MELAS overlap syndrome  
*B.R. Aravamathan, A.R. Nath, and P.S. Ghosh*

### WRITECLICK<sup>®</sup> EDITOR'S CHOICE

237 Accuracy of clinical diagnosis of Parkinson disease: A systematic review and meta-analysis

*K.A. Jellinger; Author Response: G. Logroscino, G. Rizzo, M. Copetti, S. Arcuti, D. Martino, and A. Fontana*

238 Practice guideline update summary: Corticosteroid treatment of Duchenne muscular dystrophy: Report of the Guideline Development Subcommittee of the American Academy of Neurology

*H. Topaloglu; Author Response: D. Gloss, R.T. Moxley III, S. Ashwal, M. Oskoui*

### CORRECTION

238 NDUFA-1 is not a nuclear modifier gene in Leber hereditary optic neuropathy

### RETRACTIONS

239 Risedronate therapy for prevention of hip fracture after stroke in elderly women; Risedronate therapy for prevention of hip fracture after stroke in elderly women. Reply from the Authors

239 Risedronate and ergocalciferol prevent hip fracture in elderly men with Parkinson disease

239 Amelioration of osteoporosis and hypovitaminosis D by sunlight exposure in stroke patients

### AAN ANNUAL MEETING ABSTRACTS

e20 2016 Emerging Science Program Schedule

### DEPARTMENT

In the Next Issue of *Neurology*<sup>®</sup>

Podcast at [Neurology.org](http://Neurology.org) CME Video Patient Page LOE classification LOE recommendation

Find us on Facebook [tinyurl.com/neurologyfan](http://tinyurl.com/neurologyfan) twitter [twitter.com/GreenJournal](https://twitter.com/GreenJournal)



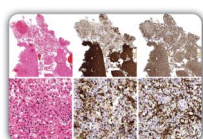

**Cover image:** Brain biopsy showing MOG-Ig seropositive inflammatory demyelination without astrocyte loss in NMOSD. See page 229.

# Neurology<sup>®</sup>

87 (2)

*Neurology* 2016;87:e18-239

**This information is current as of January 1, 2016**

**Updated Information & Services**

including high resolution figures, can be found at:  
<http://n.neurology.org/content/87/2.full>

**Permissions & Licensing**

Information about reproducing this article in parts (figures, tables) or in its entirety can be found online at:  
[http://www.neurology.org/about/about\\_the\\_journal#permissions](http://www.neurology.org/about/about_the_journal#permissions)

**Reprints**

Information about ordering reprints can be found online:  
<http://n.neurology.org/subscribers/advertise>

*Neurology*® is the official journal of the American Academy of Neurology. Published continuously since 1951, it is now a weekly with 48 issues per year. Copyright . All rights reserved. Print ISSN: 0028-3878. Online ISSN: 1526-632X.

