

# Child Neurology: Molybdenum cofactor deficiency

Madhu Nagappa, DM  
Parayil S. Bindu, DM  
Arun B. Taly, DM  
Sanjib Sinha, DM  
Rose D. Bharath, DM

Correspondence to  
Dr. Bindu:  
drpsbindu@yahoo.co.in

Molybdenum cofactor deficiency (MoCD) is a rare inherited metabolic disorder characterized by neonatal onset intractable seizures, severe psychomotor retardation, dysmorphic facies, and dislocated ocular lenses.<sup>1</sup> A characteristic biochemical profile permits early diagnosis. Although more than 100 genetically characterized patients have been reported, this number is discrepant with the actual prevalence as MoCD is often mistaken for hypoxic-ischemic encephalopathy (HIE) secondary to perinatal asphyxia. It is important to recognize MoCD to provide appropriate genetic counseling and prenatal diagnosis.<sup>2</sup> Effective pharmacotherapies that overcome the primary biochemical defect are also in the pipeline. We present a child with biochemically and genetically confirmed MoCD and discuss the clinical, imaging, biochemical, and genetic profile of this disorder.

**CASE REPORT** A 4-year-old boy from the south Indian state of Kerala presented with developmental delay and seizures. He was the only child of consanguineous parents (first cousins). He was born at term following an uneventful antenatal period with a birthweight of 3.25 kg, cried immediately at birth, and did not have features of birth asphyxia. He developed generalized seizures on the fifth day of life. The seizures remained refractory to multiple anticonvulsants at optimal dosages. He also developed episodes of intermittent sudden flexion of trunk and limbs once in 1–2 minutes. The frequency of these episodes was reduced with time and occurred in response to sound only. Since 6 months of age, he developed progressive stiffness with intermittent posturing of neck and trunk. There was no history of neurologic illness in the family.

On examination, he was irritable and poorly nourished with intermittent stridor. He had microcephaly with head circumference of 46 cm, bilaterally dislocated lenses, and could not fix or track light. He had exaggerated startle to sound. There was severe spasticity, cervical dystonia, and opisthotonus. Investigations showed normal hemogram, renal and hepatic function tests, serum vitamin B<sub>12</sub>, folic acid, and

biotinidase levels. Cytogenetic study showed normal male karyotype. Screening for amino-acidemias, organic acidemias, and disorders of fatty acid oxidation by tandem mass spectrometry drew negative results. Urine analysis for abnormal metabolites, glycosaminoglycans, total mucopolysaccharides, and organic acids was normal. Lactate (32.9 mg/dL; ref 4.5–20 mg/dL) and ammonia (67.7 mg/dL; ref 11–35 mg/dL) were mildly elevated. Mild laryngomalacia was detected on bronchoscopic examination. Brain MRI done at fourth month of life showed severe diffuse cerebral atrophy, areas of T2 shortening in bilateral basal ganglia suggestive of intracranial hemorrhage, and pontine hypoplasia with enlargement of the prepontine cistern (figure, A–D). EEG showed recurrent multifocal epileptiform discharges.

Serum homocysteine was markedly reduced (0.9 μmol/L; ref 4–12 μmol/L), and uric acid was undetectable. Examination of purine metabolites in urine showed the following: xanthine (259 mmol/mol creatinine; ref 0–43 mmol/mol creatinine), hypoxanthine (83 mmol/mol creatinine; ref 0–56 mmol/mol creatinine), inosine (5 mmol/mol creatinine; ref 0–4 mmol/mol creatinine), orotic acid (4 mmol/mol creatinine; 0–3 mmol/mol creatinine), uracil (48 mmol/mol creatinine; 0–26 mmol/mol creatinine), and dihydrothymine (11 mmol/mol creatinine; 0–10 mmol/mol creatinine). The biochemical abnormalities were characteristic of MoCD. Sequencing of coding region of *MOCS1* and *MOCS2* showed homozygous mutation in *MOCS2* c.252insC, resulting in a frameshift and early termination. This confirmed the diagnosis of MoCD.

**DISCUSSION** The differential diagnosis in a child presenting with neonatal seizures are listed in table e-1 on the *Neurology*<sup>®</sup> Web site at [Neurology.org](http://Neurology.org).<sup>3</sup> An important diagnostic clue on general physical examination was the presence of dislocated ocular lenses. Lens dislocation characterizes sulfite oxidase deficiency, MoCD, Marfan syndrome, and homocystinuria. The combination of severe global developmental delay, seizures, and dislocated ocular

Supplemental data  
at [Neurology.org](http://Neurology.org)

From the Departments of Neurology (M.N., P.S.B., A.B.T., S.S.) and Neuro-Imaging and Interventional Radiology (R.D.B.), National Institute of Mental Health and Neurosciences (NIMHANS), Bangalore, India.

Go to [Neurology.org](http://Neurology.org) for full disclosures. Funding information and disclosures deemed relevant by the authors, if any, are provided at the end of the article.



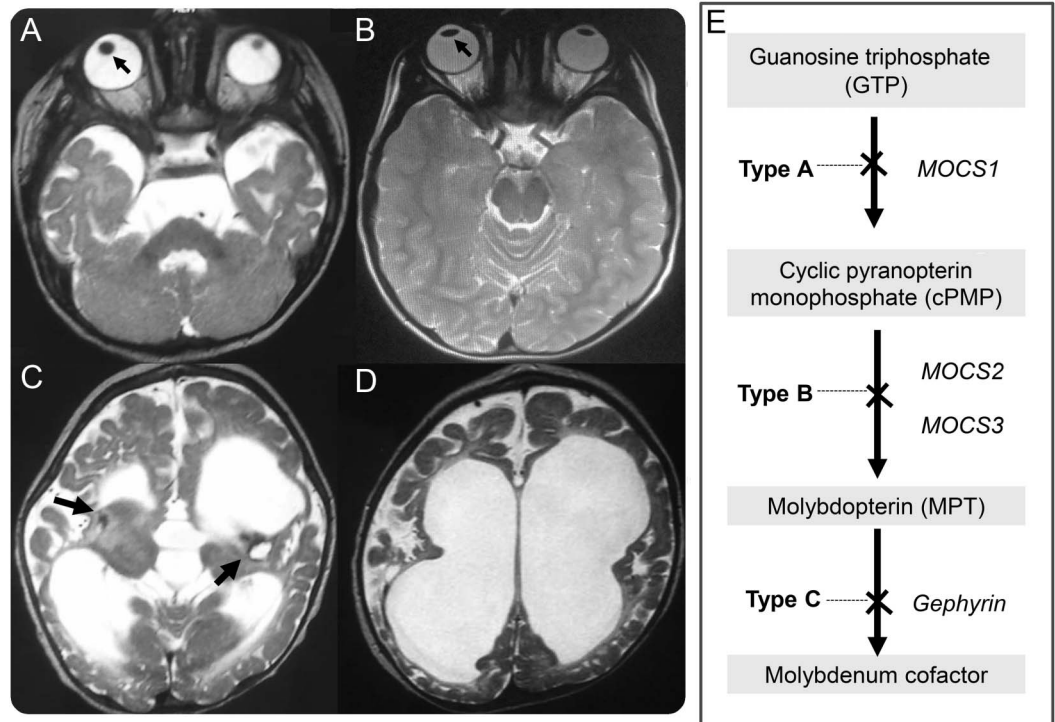

(A–D) Axial T2-weighted MRI of brain. Dislocated ocular lenses are noted in the patient (arrow). The normal biconvex shape is lost due to partial dislocation and the lens has assumed a more spherical shape. Note the normally placed biconvex ocular lenses in an unrelated 4-year-old boy with normal brain MRI (B, arrow). Additional abnormalities in the patient include pontine hypoplasia (A), areas of hemorrhage in bilateral basal ganglia (C, arrows), and severe cortical and subcortical cerebral atrophy (D) with resultant ventricular dilation and sulcal widening. (E) Major steps in molybdenum cofactor biosynthetic pathway. Guanosine triphosphate is converted to cyclic pyranopterin monophosphate by *MOCS1*, which is subsequently converted to molybdopterin by *MOCS2* and *MOCS3*. Gephyrin mediates the conversion from molybdopterin to molybdenum cofactor. Based on these 3 major steps, molybdenum cofactor deficiency is categorized into 3 subtypes, A, B, and C, involving genetic mutations in *MOCS1*, *MOCS2*, and *Gephyrin*, respectively (modified and adapted from reference 1).

lenses is characteristic of MoCD and isolated sulfite oxidase deficiency.<sup>1</sup> The clinical and imaging profiles of both these disorders are similar and they can be distinguished based on the biochemical and genetic abnormalities.<sup>4</sup>

MoCD is a rare autosomal recessive neurometabolic disorder of childhood. Patients reported so far belong to diverse ethnic backgrounds, but the incidence in the general population is not known due to lack of epidemiologic studies. The disorder presents classically with neonatal onset refractory seizures, marked global developmental delay, microcephaly, abnormal muscle tone, and markedly reduced lifespan.<sup>5</sup> Clinical signs of progressive pyramidal and extrapyramidal dysfunction ensue.<sup>5</sup> Dysmorphic features include long face, puffy cheeks, widely spaced eyes, elongated palpebral fissure, thick lips, long philtrum, and small nose. Feeding difficulty, failure to thrive, and screaming episodes are common.<sup>6</sup> Cortical damage, myopia, and lens dislocation contribute to impaired vision, which is universal.<sup>5</sup> Other uncommon features include renal stones, intermittent microscopic hematuria, skeletal abnormalities, laryngomalacia,

autonomic dysfunction, and metabolic and lactic acidosis. Macrocephaly may occur exceptionally due to hydrocephalus.<sup>1,6,5</sup> Clinical phenotype is expanding with recognition of lens dislocation as forme fruste of neurologic manifestations, neonatal hyperekplexia with startle and flexor spasms leading to apnea without any electrographic seizure, and adult-onset progressive parkinsonism-dystonia syndrome.<sup>7</sup> The majority of the affected individuals die of the illness within the first few days or weeks of life.<sup>6</sup> Late-onset, milder phenotype with survival into adult life and neurologically asymptomatic patients detected during sibling screening are also reported.

Brain MRI abnormalities evolve sequentially with time. Global cerebral infarction with edema and restriction in diffusion-weighted images are noted in early stages.<sup>5,8</sup> Basal ganglia, thalami, cerebral peduncles, and subthalamic nuclei are also affected early.<sup>5</sup> This is eventually replaced by severe cystic leukomalacia with an antero-posterior gradient and greater involvement of the posterior regions of cerebral cortex.<sup>5,8</sup> Dysgenesis of corpus callosum, and a distinctive band of intermediate signal intensity at the

gray-white junction, may occur.<sup>6,5</sup> Posterior fossa abnormalities include pontocerebellar atrophy and retrocerebellar cyst.<sup>5</sup> Isolated hyperintensities of globus pallidi and skeletal abnormalities are rare. Dislocated ocular lenses can be discerned in the MRI sections that include the ocular globe. Several points distinguish MoCD from HIE (table e-2).<sup>5</sup> EEG evidence of multifocal epileptiform discharges and burst-suppression is a reflection of extensive cerebral damage.<sup>9</sup>

Molybdenum is an essential trace element that is incorporated into a cofactor by a complex biosynthetic pathway, mediated by 4 genes: *MOCS1*, *MOCS2*, *MOCS3*, and *gephyrin (GPHN)*.<sup>1,6</sup> More than 60 pathogenic mutations in 3 genes, *MOCS1*, *MOCS2*, and *GPHN*, cause MoCD and result in loss of molybdenum cofactor-dependent enzyme activity. The commonest mutation is c.726-727delAA in the *MOCS2* gene. MoCD can be classified into types A, B, and C depending on the site of defect in its biosynthetic pathway (figure, E). Type A is the commonest, but there are no phenotypic differences between the different types.<sup>9</sup>

Molybdenum cofactor is crucial for the catalytic activity of enzymes xanthine oxidase, sulfite oxidase, nitrogenases, and nitrate reductase. Sulfite oxidase is the terminal enzyme that detoxifies sulfites. Xanthine dehydrogenase plays a role in purine metabolism and converts xanthine and hypoxanthine to uric acid. Aldehyde dehydrogenase converts aldehyde to acids.<sup>5</sup> Brain autopsy findings mirror the MRI picture. There is extensive neuronal loss, reactive astrogliosis, and spongiosis. Abnormal accumulation of sulfite due to loss of sulfite oxidase activity in MoCD is responsible for excitotoxic neuronal injury.<sup>5</sup>

Biochemical abnormalities that characterize MoCD are a reflection of deficient functioning of molybdenum cofactor-dependent enzymes xanthine oxidase and sulfite oxidase. The most consistent and classical biochemical abnormality is markedly reduced or undetectable uric acid in serum secondary to deficiency of xanthine dehydrogenase. Uric acid is a useful screening tool and should form a part of routine evaluation of a patient with neonatal seizures. A word of caution is that milder phenotypes may have plasma uric acid at just the lower end of the laboratory reference range. Urinary purine metabolites, namely xanthine and hypoxanthine, are markedly elevated. Sulfite oxidase deficiency results in increased urinary excretion of S-sulfocysteine and thiosulfate. S-sulfocysteine can be detected by urine dipstick test or measured by mass spectrometry.<sup>1,4,6</sup> The test can be falsely negative if a fresh urine sample is not analyzed. Decreased sulfite oxidase activity in cultured skin fibroblasts can be demonstrated.<sup>6</sup>

MoCD carries a poor prognosis. Uric acid is an antioxidant and scavenges excitotoxic free radicals.

Theoretically, uric acid supplementation may reduce or limit neuronal injury occurring in MoCD due to hypouricemia and increased oxidative stress. Its practical utility remains to be established. NMDA receptor inhibition with dextromethorphan, thiamine, and cysteine supplementation and diet low in sulfur-containing amino acids have been tried without any benefit. Pyridoxine has been shown to improve seizure frequency without affecting the underlying metabolic defect. Experimental therapy with IV cyclic pyranopterin monophosphate has been shown to benefit MoCD type A only.<sup>9</sup> This compound is ideally initiated at birth at a dose of 80  $\mu\text{g}\cdot\text{kg}^{-1}\cdot\text{d}^{-1}$  and increased to 240  $\mu\text{g}\cdot\text{kg}^{-1}\cdot\text{d}^{-1}$ . Neurocognitive outcome is markedly improved and lifelong therapy is recommended.<sup>9</sup> Molybdate therapy may benefit those with mutations in the *GEPH* gene.<sup>2</sup> It is now possible to establish diagnosis in the prenatal period by mutational analysis or linkage studies in families where the specific genetic defect is known or by estimating sulfite oxidase in chorionic villus tissue.<sup>2</sup> Prenatal diagnosis has the advantage of permitting decision regarding continuation of pregnancy and initiation of early treatment in the newborn child to arrest the illness.<sup>2</sup>

MoCD should be considered in any child with global developmental delay and seizures in the setting of dysmorphic facies, dislocated ocular lenses, and hypouricemia. Brain MRI should be used judiciously to distinguish MoCD from HIE, with is a close differential diagnosis. Early diagnosis is essential to avail benefit of emerging therapies.

## AUTHOR CONTRIBUTIONS

M. Nagappa: wrote the first draft. P.S. Bindu: study concept and design, data analysis and interpretation, approved final draft. A.B. Taly: study supervision, critical revision of the manuscript for important intellectual content. S. Sinha: study supervision, critical revision of the manuscript for important intellectual content. Rose D. Bharath: analyzed and interpreted MRI data.

## STUDY FUNDING

No targeted funding reported.

## DISCLOSURE

The authors report no disclosures relevant to the manuscript. Go to [Neurology.org](http://www.neurology.org) for full disclosures.

## REFERENCES

1. Johnson JL, Duran M. Molybdenum cofactor deficiency and isolated sulfite oxidase deficiency. In: Scriver CR, Beaudet AL, Sly WS, Valle D, editors. *The Metabolic and Molecular Bases of Inherited Disease*. Vol. II. New York: McGraw-Hill; 2001:3163–3177.
2. Johnson JL. Prenatal diagnosis of molybdenum cofactor deficiency and isolated sulfite oxidase deficiency. *Prenatal Diagn* 2003;23:6–8.
3. Panayiotopoulos CP. Neonatal seizures, neonatal syndromes. In: *The Epilepsies: Seizures, Syndromes and Management*. Oxfordshire, UK: Bladon Medical Publishing; 2005. Available at: <http://www.ncbi.nlm.nih.gov/books/NBK2599/>. Accessed June 4, 2015.

4. Bindu PS, Christopher R, Mahadevan A, Bharath RD. Clinical and imaging observations in isolated sulfite oxidase deficiency. *J Child Neurol* 2011;26:1036–1040.
5. Vijayakumar K, Gunny R, Grunewald S, et al. Clinical neuroimaging features and outcome in molybdenum cofactor deficiency. *Pediatr Neurol* 2011;45:246–252.
6. Bayram E, Topcu Y, Karakaya P, et al. Molybdenum cofactor deficiency: review of 12 cases (MoCD and review). *Eur J Paediatr Neurol* 2013;17:1–6.
7. Alkufri F, Harrower T, Rahman Y, et al. Molybdenum cofactor deficiency presenting with a parkinsonism-dystonia syndrome. *Movement Disord* 2013;28:399–401.
8. Higuchi R, Sugimoto T, Tamura A, et al. Early features in neuroimaging of two siblings with molybdenum cofactor deficiency. *Pediatrics* 2013;133:e267–e271.
9. Hitzert MM, Bos AF, Bergman KA, et al. Favorable outcome in a newborn with molybdenum cofactor type A deficiency treated with cPMP. *Pediatrics* 2012;130:e1005–e1010.

# Neurology®

**Child Neurology: Molybdenum cofactor deficiency**  
Madhu Nagappa, Parayil S. Bindu, Arun B. Taly, et al.  
*Neurology* 2015;85:e175-e178  
DOI 10.1212/WNL.0000000000002194

**This information is current as of December 7, 2015**

<b>Updated Information &amp; Services</b>	including high resolution figures, can be found at: <a href="http://n.neurology.org/content/85/23/e175.full">http://n.neurology.org/content/85/23/e175.full</a>
<b>Supplementary Material</b>	Supplementary material can be found at: <a href="http://n.neurology.org/content/suppl/2015/12/05/WNL.0000000000002194.DC1">http://n.neurology.org/content/suppl/2015/12/05/WNL.0000000000002194.DC1</a>
<b>References</b>	This article cites 7 articles, 0 of which you can access for free at: <a href="http://n.neurology.org/content/85/23/e175.full#ref-list-1">http://n.neurology.org/content/85/23/e175.full#ref-list-1</a>
<b>Subspecialty Collections</b>	This article, along with others on similar topics, appears in the following collection(s): <b>Neonatal seizures</b> <a href="http://n.neurology.org/cgi/collection/neonatal_seizures">http://n.neurology.org/cgi/collection/neonatal_seizures</a>
<b>Permissions &amp; Licensing</b>	Information about reproducing this article in parts (figures, tables) or in its entirety can be found online at: <a href="http://www.neurology.org/about/about_the_journal#permissions">http://www.neurology.org/about/about_the_journal#permissions</a>
<b>Reprints</b>	Information about ordering reprints can be found online: <a href="http://n.neurology.org/subscribers/advertise">http://n.neurology.org/subscribers/advertise</a>

*Neurology*® is the official journal of the American Academy of Neurology. Published continuously since 1951, it is now a weekly with 48 issues per year. Copyright © 2015 American Academy of Neurology. All rights reserved. Print ISSN: 0028-3878. Online ISSN: 1526-632X.

