

Neurology[®]

Table of Contents

Volume 82, Number 4, January 28, 2014

Neurology.org

THE MOST WIDELY READ AND HIGHLY CITED PEER-REVIEWED
NEUROLOGY JOURNAL



IN FOCUS

- 285 Spotlight on the January 28 Issue
- 350 This Week's *Neurology*[®] Podcast

EDITORIALS

- 286 Expanding the genetics of huntingtonism
A. Feigin and K. Talbot
- 288 Amantadine's role in the treatment of
levodopa-induced dyskinesia
R.L. Rodnitzky and N.S. Narayanan
- 290 Risk of dementia after fluctuating mild cognitive
impairment: When the yo-yoing stops
A.B. Zonderman and G.A. Dore

ARTICLES

- 292 *C9orf72* expansions are the most common genetic
cause of Huntington disease phenocopies
*D.J. Hensman Moss, M. Poulter, J. Beck, J. Hehir,
J.M. Polke, T. Campbell, G. Adamson, E. Mudanohwo,
P. McColgan, A. Haworth, E.J. Wild, M.G. Sweeney,
H. Houlden, S. Mead, and S.J. Tabrizi*
Editorial, p. 286
- 300 Withdrawing amantadine in dyskinetic patients with
Parkinson disease: The AMANDYSK trial
*F. Ory-Magne, J.-C. Corvol, J.-P. Azulay,
A.-M. Bonnet, C. Brefel-Courbon, P. Damier,
E. Dellapina, A. Destée, F. Durif, M. Galitzky,
T. Lebouvier, W. Meissner, C. Thalamas, F. Tison,
A. Salis, A. Sommet, F. Viallet, M. Vidailhet, and
O. Rascol, on behalf of the NS-Park CIC Network*
▲ Editorial, p. 288
- 308 Characterizing mild cognitive impairment in incident
Parkinson disease: The ICICLE-PD Study
*A.J. Yarnall, D.P. Breen, G.W. Duncan, T.K. Khoo,
S.Y. Coleman, M.J. Firbank, C. Nombela,
S. Winder-Rhodes, J.R. Evans, J.B. Rowe,
B. Mollenhauer, N. Kruse, G. Hudson, P.F. Chinnery,
J.T. O'Brien, T.W. Robbins, K. Wesnes, D.J. Brooks,
R.A. Barker, and D.J. Burn, on behalf of the ICICLE-PD
Study Group*

- 317 Higher risk of progression to dementia in mild cognitive
impairment cases who revert to normal
*R.O. Roberts, D.S. Knopman, M.M. Mielke, R.H. Cha,
V.S. Pankratz, T.J.H. Christianson, Y.E. Geda, B.F. Boeve,
R.J. Ivnik, E.G. Tangalos, W.A. Rocca, and R.C. Petersen*
📖 📄 Editorial, p. 290
- 326 Amyloid deposition is decreasing in aging brains:
An autopsy study of 1,599 older people
E. Kövari, F.R. Herrmann, C. Bouras, and G. Gold
- 332 Alcohol consumption and cognitive decline in early old age
*S. Sabia, A. Elbaz, A. Britton, S. Bell, A. Dugravot,
M. Shipley, M. Kivimaki, and A. Singh-Manoux*
📖 📄 OPEN
- 340 Eighteen-year trends in stroke mortality and the
prognostic influence of comorbidity
*M. Schmidt, J.B. Jacobsen, S.P. Johnsen, H.E. Bøtker,
and H.T. Sørensen*
- 351 Cardiac dysfunction after aneurysmal subarachnoid
hemorrhage: Relationship with outcome
*I. van der Bilt, D. Hasan, R. van den Brink, M.-J. Cramer,
M. van der Jagt, F. van Kooten, J. Meertens, M. van den
Berg, R. Groen, F. ten Cate, O. Kamp, M. Götte, J. Horn,
J. Groeneveld, P. Vandertop, A. Algra, F. Visser,
A. Wilde, and G. Rinke, on behalf of the SEASAH (Serial
Echocardiography After Subarachnoid Hemorrhage)
Investigators*
- 359 High-dose midazolam infusion for refractory status
epilepticus
*A. Fernandez, H. Lantigua, C. Lesch, B. Shao, B. Foreman,
J.M. Schmidt, L.J. Hirsch, S.A. Mayer, and J. Claassen*
📖 ▲

GLOBAL PERSPECTIVES

- 366 Reforms in academic neurology: Needs of a rapidly
changing India
M. Sharma

CLINICAL/SCIENTIFIC NOTES

- 368 KCNQ2 encephalopathy: Delineation of the
electroclinical phenotype and treatment response
*A.L. Numis, M. Angriman, J.E. Sullivan, A.J. Lewis,
P. Striano, R. Nabbout, and M.R. Cilio*
📖 ▲

CONTINUED

Neurology[®]

Table of Contents

continued



REFLECTIONS: NEUROLOGY AND THE HUMANITIES

- e24 Villages
A. Budhram

NEUROIMAGES

- 371 MRI hydrographic 3D sequences in CADASIL
V.C. Mendes Coelho, D. Bertholdo, S.E. Ono, and
A. de Carvalho Neto

RESIDENT & FELLOW SECTION

- e26 Mystery Case: A 63-year-old man with progressive
proximal pain and weakness
P.D. Scripko, A.A. Amato, and A. Puig
- e30 Pearls & Oy-sters: A rare case of neurotrichinosis
with MRI
C.M. McDonald, P. Tai, and T. Krings
- e33 Teaching NeuroImages: Neuromyelitis optica
misdiagnosed as spinal cord tumor
G. Tsvigoulis, S. Kontokostas, E. Boviatsis, A. Bonakis,
L. Stefanis, and K. Voumvourakis

PATIENT PAGE

- e34 Mild cognitive impairment and progression to dementia:
New findings
J.C.S. Breitner

WRITECLICK: EDITOR'S CHOICE

- 372 Aquaporin-4 antibody-positive cases beyond current
diagnostic criteria for NMO spectrum disorders
S. Blum, B. Wilson, K. Prain, R. Wong, D. Gills;
Author Response: D.K. Sato, T. Takahashi, K. Fujihara
- 372 Thalamic glutamate/glutamine in restless legs syndrome:
Increased and related to disturbed sleep
I. Jordan, D. Murray
- 373 Subcortical epilepsy?
J. Verghese, I. Rapin

DEPARTMENTS

- 374 Book Review
- A30 In the Next Issue of *Neurology*[®]

Podcast at www.neurology.org CME Video Patient Page LOE classification LOE recommendation



tinyurl.com/neurologyfan twitter.com/GreenJournal



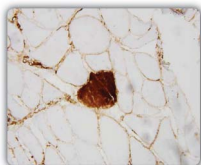

Cover image: Left biceps biopsy of a patient presenting progressive proximal pain and weakness showing membrane attack complex (MAC) deposition. See page e26.

Look for **Publish Ahead of Print** articles and editorials under the Ahead of Print tab at Neurology.org

Neurology®

82 (4)

Neurology 2014;82:e30-374

This information is current as of January 1, 2014

Updated Information & Services	including high resolution figures, can be found at: http://n.neurology.org/content/82/4.full
Permissions & Licensing	Information about reproducing this article in parts (figures, tables) or in its entirety can be found online at: http://www.neurology.org/about/about_the_journal#permissions
Reprints	Information about ordering reprints can be found online: http://n.neurology.org/subscribers/advertise

Neurology® is the official journal of the American Academy of Neurology. Published continuously since 1951, it is now a weekly with 48 issues per year. Copyright . All rights reserved. Print ISSN: 0028-3878. Online ISSN: 1526-632X.

