# Teaching NeuroImages: Diffuse cerebral neurosarcoidosis mimicking gliomatosis cerebri

Ramnath Santosh  
Ramanathan, MD  
Konark Malhotra, MD  
Thomas Scott, MD

Correspondence to  
Dr. Ramanathan:  
dr.santosh7@gmail.com

**Figure** Imaging and histologic findings



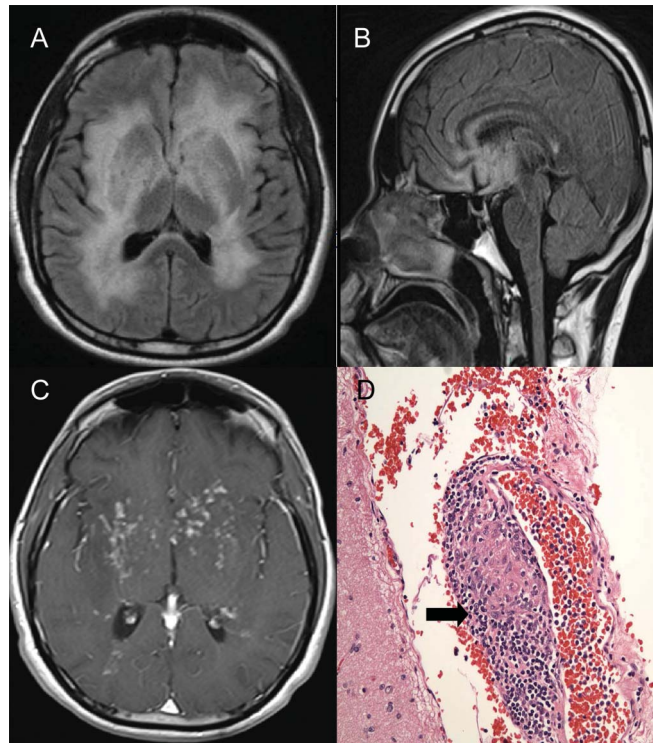

(A) MRI axial fluid-attenuated inversion recovery (FLAIR) sequence demonstrating extensive periventricular white matter, and basal ganglia hyperintensities. (B) Sagittal FLAIR demonstrating corpus callosal hyperintensity. (C) Contrast-enhanced T1 showing multiple punctate enhancing lesions in subcortical white matter suggesting infection or malignancy. (D) Hematoxylin & eosin staining showing granulomatous inflammation (arrow), consistent with neurosarcoidosis.

A 30-year-old man with a history of bipolar disease presented with 6 months of cognitive decline, unsteady gait, urinary retention, and bilateral upper extremity tremors. Multiple punctate enhancing lesions were seen on brain MRI (figure). Differential diagnosis included infection (viral, tuberculosis, or cryptococcus), toxic leukoencephalopathy, gliomatosis cerebri, angiocentric lymphoma, and neurosarcoidosis. CT chest scan, CSF studies, HIV testing, hepatitis panel, drug screen, and vasculitis panel were negative. Brain biopsy revealed neurosarcoidosis. The patient responded well to high-dose steroids and IV cyclophosphamide. MRI in neurosarcoidosis often reveals enhancing periventricular white matter lesions, in this case mimicking diffuse gliomatosis cerebri.<sup>1,2</sup>

## AUTHOR CONTRIBUTIONS

Dr. Ramanathan, Dr. Malhotra, and Dr. Scott: design and interpretation of the study and preparation of the manuscript.

## STUDY FUNDING

No targeted funding reported.

## DISCLOSURE

The authors report no disclosures relevant to the manuscript. Go to [Neurology.org](http://Neurology.org) for full disclosures.

## REFERENCES

1. Scott TF. Neurosarcoidosis: progress and clinical aspects. *Neurology* 1993;43:8–12.
2. Desclee P, Rommel D, Hernalsteen D, Godfraind C, Coene BD, Cosnard G. Gliomatosis cerebri, imaging findings of 12 cases. *J Neuroradiol* 2010;37:148–158.

Download teaching slides:  
[www.neurology.org](http://www.neurology.org)

From the Department of Neurology, Drexel University College of Medicine, Allegheny General Hospital, Pittsburgh, PA.

# Neurology®

## Teaching *NeuroImages*: Diffuse cerebral neurosarcoidosis mimicking gliomatosis cerebri

Ramnath Santosh Ramanathan, Konark Malhotra and Thomas Scott

*Neurology* 2013;81:e46

DOI 10.1212/WNL.0b013e3182a08d47

**This information is current as of August 12, 2013**

<b>Updated Information &amp; Services</b>	including high resolution figures, can be found at: <a href="http://n.neurology.org/content/81/7/e46.full">http://n.neurology.org/content/81/7/e46.full</a>
<b>Supplementary Material</b>	Supplementary material can be found at: <a href="http://n.neurology.org/content/suppl/2013/08/11/81.7.e46.DC1">http://n.neurology.org/content/suppl/2013/08/11/81.7.e46.DC1</a>
<b>References</b>	This article cites 2 articles, 1 of which you can access for free at: <a href="http://n.neurology.org/content/81/7/e46.full#ref-list-1">http://n.neurology.org/content/81/7/e46.full#ref-list-1</a>
<b>Permissions &amp; Licensing</b>	Information about reproducing this article in parts (figures, tables) or in its entirety can be found online at: <a href="http://www.neurology.org/about/about_the_journal#permissions">http://www.neurology.org/about/about_the_journal#permissions</a>
<b>Reprints</b>	Information about ordering reprints can be found online: <a href="http://n.neurology.org/subscribers/advertise">http://n.neurology.org/subscribers/advertise</a>

*Neurology*® is the official journal of the American Academy of Neurology. Published continuously since 1951, it is now a weekly with 48 issues per year. Copyright © 2013 American Academy of Neurology. All rights reserved. Print ISSN: 0028-3878. Online ISSN: 1526-632X.

