

Neurology[®]

Table of Contents

Volume 81, Number 6, August 6, 2013

Neurology.org

THE MOST WIDELY READ AND HIGHLY CITED PEER-REVIEWED
NEUROLOGY JOURNAL



IN FOCUS

- 515 Spotlight on the August 6 Issue
- 551 This Week's *Neurology*[®] Podcast

EDITORIALS

- 516 Different β -amyloid binding patterns in Alzheimer and Parkinson diseases: It's the network!
D. Eidelberg and W. Martin
- 518 Optic nerve head component analysis enters the clinic: Will multifocal ERG be the next OCT?
M. Dinkin and M.J. Thurtell

ARTICLES

- 520 Principal component analysis of PiB distribution in Parkinson and Alzheimer diseases
M.C. Campbell, J. Markham, H. Flores, J.M. Hartlein, A.M. Goate, N.J. Cairns, T.O. Videen, and J.S. Perlmutter
Editorial, p. 516
- 528 Anemia and risk of dementia in older adults: Findings from the Health ABC study
C.H. Hong, C. Falvey, T.B. Harris, E.M. Simonsick, S. Satterfield, L. Ferrucci, A.L. Metti, K.V. Patel, and K. Yaffe
- 534 Visualization of nigrosome 1 and its loss in PD: Pathoanatomical correlation and in vivo 7 T MRI
A.I. Blazejewska, S.T. Schwarz, A. Pitiot, M.C. Stephenson, J. Lowe, N. Bajaj, R.W. Bowtell, D.P. Auer, and P.A. Gowland
- 541 Identification of a novel risk variant in the *FUS* gene in essential tremor
Y.-R. Wu, J.N. Foo, L.C.S. Tan, C.-M. Chen, K.M. Prakash, Y.-C. Chen, J.-X. Bei, W.-L. Au, C.W. Chang, T.-Y. Wong, J.-J. Liu, Y. Zhao, and E.-K. Tan
- 545 Optic nerve head component responses of the multifocal electroretinogram in MS
T.C. Frohman, S.C. Beh, S. Saidha, Z. Schnurman, D. Conger, A. Conger, J.N. Ratchford, C. Lopez, S.L. Galetta, P.A. Calabresi, L.J. Balcer, A.J. Green, and E.M. Frohman
 Editorial, p. 518

- 552 Teriflunomide effect on immune response to influenza vaccine in patients with multiple sclerosis
A. Bar-Or, M.S. Freedman, M. Kremenchutzky, F. Menguy-Vacheron, D. Bauer, S. Jodl, P. Truffinet, M. Benamor, S. Chambers, and P.W. O'Connor
- 559 Mortality after hemorrhagic stroke: Data from general practice (The Health Improvement Network)
A. González-Pérez, D. Gaist, M.-A. Wallander, G. McFeat, and L.A. García-Rodríguez
See, p. 566
- 566 Antithrombotic drugs and risk of hemorrhagic stroke in the general population
L.A. García-Rodríguez, D. Gaist, J. Morton, C. Cookson, and A. González-Pérez
 See, p. 559
- 575 Relevance of stroke subtype in vascular risk prediction
A. Ois, E. Cuadrado-Godia, A. Rodríguez-Campello, E. Giralte-Steinhauer, J. Jiménez-Conde, M. Lopez-Cuiña, M. Ley, C. Soriano, and J. Roquer
- 581 Role of trauma and infection in childhood hemorrhagic stroke due to vascular lesions
N.S. Singhal, N.K. Hills, S. Sidney, and H.J. Fullerton

GLOBAL PERSPECTIVES

- 585 NeuroInterp: A method for facilitating neuroimaging research on cerebral malaria
M.J. Potchen, S.D. Kampondeni, K. Ibrahim, J. Bonner, K.B. Seydel, T.E. Taylor, and G.L. Birbeck

VIEWS & REVIEWS

- 589 Rating scales for musician's dystonia: The state of the art
D.A. Peterson, P. Berque, H.-C. Jabusch, E. Altenmüller, and S.J. Frucht

CLINICAL/SCIENTIFIC NOTES

- 599 Cerebral hyperperfusion syndrome: A novel presentation of internal carotid artery dissection
J. Pinho, S. Rocha, S. Varanda, M. Ribeiro, J. Rocha, and C. Ferreira

CONTINUED

Neurology[®]

Table of Contents

continued



NEUROIMAGES

- 602 Giant left middle fossa VII nerve schwannoma associated with amnesia
A. Cunha, D. Seixas, L. Mascarenhas, M. Resende, A. Furtado, and A.R. Figueiredo Ribeiro

RESIDENT & FELLOW SECTION

- e35 Pearls & Oy-sters: Transient Horner syndrome associated with autonomic dysreflexia
J.J. Cragg and A.V. Krassioukov
- e38 Teaching NeuroImages: Reversible cognitive impairment with bithalamic lesions caused by a dural arteriovenous fistula
E. Iwasawa, S. Ishibashi, K. Miki, Y. Yoshino, S. Nemoto, and H. Mizusawa
- e40 Teaching NeuroImages: Terson syndrome in cortical venous sinus thrombosis
A. Takkar, P. Kesav, V. Lal, and A. Gupta

WRITECLICK: EDITOR'S CHOICE

- 603 Pearls and Oy-sters: Central fourth nerve palsies
N.R. Miller; Author Response: D.R. Gold, R. Shin, S. Galetta
- 603 Stroke prognostication using age and NIH Stroke Scale: SPAN-100
R. Yufe; Author Response: G. Saposnik

CORRECTION

- 604 Brain reserve and cognitive reserve in multiple sclerosis: What you've got and how you use it

DEPARTMENTS

- 605 Book Review
- A25 In the Next Issue of *Neurology*[®]

Podcast at www.neurology.org CME Video Patient Page LOE classification LOE recommendation



tinyurl.com/neurologyfan twitter.com/GreenJournal



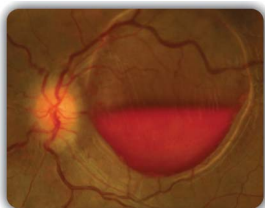

Cover image: Detail of fundus showing large premacular sub-internal limiting membrane and subhyaloid bleed in the left eye in a patient with Terson syndrome. See page e40.

Look for **Publish Ahead of Print** articles and editorials under the Ahead of Print tab at Neurology.org

Neurology[®]

81 (6)

Neurology 2013;81:e35-605

This information is current as of January 1, 2013

Updated Information & Services	including high resolution figures, can be found at: http://n.neurology.org/content/81/6.full
Permissions & Licensing	Information about reproducing this article in parts (figures, tables) or in its entirety can be found online at: http://www.neurology.org/about/about_the_journal#permissions
Reprints	Information about ordering reprints can be found online: http://n.neurology.org/subscribers/advertise

Neurology® is the official journal of the American Academy of Neurology. Published continuously since 1951, it is now a weekly with 48 issues per year. Copyright . All rights reserved. Print ISSN: 0028-3878. Online ISSN: 1526-632X.

