

# Neurology<sup>®</sup>

## Table of Contents

Volume 81, Number 5, July 30, 2013

Neurology.org

THE MOST WIDELY READ AND HIGHLY CITED PEER-REVIEWED  
NEUROLOGY JOURNAL



### IN FOCUS

- 405 Spotlight on the July 30 Issue
- 462 This Week's *Neurology*<sup>®</sup> Podcast

### EDITORIALS

- 406 Holding on to statins in Parkinson disease  
*E.-K. Tan and L.C.S. Tan*
- 408 Moving from gene discovery to clinical trials in  
Hutchinson-Gilford progeria syndrome  
*A.A. King and G.L. Heyer*

### ARTICLES

- 410 Discontinuation of statin therapy associates with  
Parkinson disease: A population-based study  
*Y.-C. Lee, C.-H. Lin, R.-M. Wu, M.-S. Lin, J.-W. Lin,  
C.-H. Chang, and M.-S. Lai*  
**Editorial, p. 406**
- 417 Motor function in the elderly: Evidence for the reserve  
hypothesis  
*A. Elbaz, P. Vicente-Vytopilova, B. Tavernier, S. Sabia,  
J. Dumurgier, B. Mazoyer, A. Singh-Manoux, and  
C. Tzourio*
- 427 Neurologic features of Hutchinson-Gilford progeria  
syndrome after lonafarnib treatment  
*N.J. Ullrich, M.W. Kieran, D.T. Miller, L.B. Gordon,  
Y.-J. Cho, V.M. Silvera, A. Giobbie-Hurder, D. Neuberger,  
and M.E. Kleinman*  
**▲ Editorial, p. 408**
- 431 Cranial autonomic symptoms in pediatric migraine are  
the rule, not the exception  
*A.A. Gelfand, A.C. Reider, and P.J. Goadsby*
- 435 Comment: Cranial autonomic symptoms typify migraine  
in children and adolescents  
*R.B. Lipton*
- 437 Preclinical Alzheimer disease and risk of falls  
*S.L. Stark, C.M. Roe, E.A. Grant, H. Hollingsworth,  
T.L. Benzinger, A.M. Fagan, V.D. Buckles, and J.C. Morris*
- 441 Comment: Brain amyloid increases the risk of falls  
*R. Camicioli*

- 444 High pro-BNP levels predict the occurrence of atrial  
fibrillation after cryptogenic stroke  
*M. Rodríguez-Yáñez, S. Arias-Rivas,  
M. Santamaría-Cadavid, T. Sobrino, J. Castillo, and  
M. Blanco*
- 448 JURaSSiC: Accuracy of clinician vs risk score prediction  
of ischemic stroke outcomes  
*G. Saposnik, R. Cote, M. Mamdani, S. Raptis,  
K.E. Thorpe, J. Fang, D.A. Redelmeier, and L.B. Goldstein*

### SPECIAL ARTICLES

- 456 Primary progressive aphasia and the language network:  
The 2013 H. Houston Merritt Lecture  
*M.-M. Mesulam*
- 463 Evidence-based guideline: Treatment of tardive  
syndromes: Report of the Guideline Development  
Subcommittee of the American Academy of  
Neurology  
*R. Bhidayasiri, S. Fahn, W.J. Weiner, G.S. Gronseth,  
K.L. Sullivan, and T.A. Zesiewicz*

### CONTEMPORARY ISSUES

- 470 Supply and demand analysis of the current and future  
US neurology workforce  
*T.M. Dall, M.V. Storm, R. Chakrabarti, O. Drogan,  
C.M. Keran, P.D. Donofrio, V.W. Henderson,  
H.J. Kaminski, J.C. Stevens, and T.R. Vidic*
- 479 The Workforce Task Force Report: Clinical implications  
for neurology  
*W.D. Freeman, K.A. Vatz, R.C. Griggs, and T. Pedley*

### VIEWS & REVIEWS

- 487 Imaging markers for Alzheimer disease: Which vs how  
*G.B. Frisoni, M. Bocchetta, G. Chételat,  
G.D. Rabinovici, M.J. de Leon, J. Kaye, E.M. Reiman,  
P. Scheltens, F. Barkhof, S.E. Black, D.J. Brooks,  
M.C. Carrillo, N.C. Fox, K. Herholz, A. Nordberg,  
C.R. Jack, Jr, W.J. Jagust, K.A. Johnson, C.C. Rowe,  
R.A. Sperling, W. Thies, L.-O. Wahlund, M.W. Weiner,  
P. Pasqualetti, and C. DeCarli, for ISTAART's  
NeuroImaging Professional Interest Area*

CONTINUED

# Neurology<sup>®</sup>

## Table of Contents

*continued*



501 Prehospital stroke care: New prospects for treatment and clinical research  
*H.J. Audebert, J.L. Saver, S. Starkman, K.R. Lees, and M. Endres*

### CLINICAL/SCIENTIFIC NOTES

509 From the thalamus with love: A rare window into the locus of emotional synesthesia  
*T.A. Schweizer, Z. Li, C.E. Fischer, M.P. Alexander, S.D. Smith, S.J. Graham, and L. Fornazarri*

### NEUROIMAGES

511 Meningioangiomas: A rare presentation with progressive cortical blindness  
*A. Shah, D. Korya, B.T. Larsen, M. Torres, K. Drake, and J. La Wall*

### RESIDENT & FELLOW SECTION

e27 Teaching *NeuroImages*: Rosai-Dorfman disease presenting with progressive early-onset cerebellar ataxia  
*C. Candeias da Silva, J.L. Pedroso, F.M. Moraes, R.L.M. Rivero, F.M. Callegari, F. Araujo, Jr, F.F. Toso, J.N. Stávale, and O.G.P. Barsottini*

e29 Teaching *NeuroImages*: Snake eyes appearance in MRI in patient with ALS  
*S. Sharma, A. Murgai, P.P. Nair, and A. Ramesh*

e30 Teaching *NeuroImages*: An unusual cause of conus medullaris syndrome  
*G. Wei, X. Kang, X. Liu, and H. Yin*

### PATIENT PAGE

e32 Alzheimer disease: Which test is best?  
*S. Karceski*

### WRITECLICK: EDITOR'S CHOICE

513 Patients with unresponsive wakefulness syndrome respond to the pain cries of other people  
*J.L. Bernat*

513 HCN channels: Function and clinical implications  
*D. Burke, J. Howells, S.E. Tomlinson*

514 Atypical manifestations and poor outcome of herpes simplex encephalitis in the immunocompromised  
*R.B. Tenser; Author Response: A. Nath*

### DEPARTMENT

A17 In the Next Issue of *Neurology*<sup>®</sup>

Podcast at [www.neurology.org](http://www.neurology.org) CME Video Patient Page LOE classification LOE recommendation

Find us on Facebook [tinyurl.com/neurologyfan](http://tinyurl.com/neurologyfan) twitter [twitter.com/GreenJournal](http://twitter.com/GreenJournal)



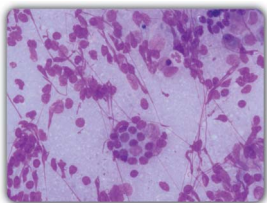

**Cover image:** Cervical lymph node biopsy shows emperipolesis: histiocytes with abundant cytoplasm and engulfed viable lymphocytes, classically seen in Rosai-Dorfman disease. See page e27.

Look for **Publish Ahead of Print** articles and editorials under the Ahead of Print tab at [Neurology.org](http://Neurology.org)

# Neurology<sup>®</sup>

81 (5)

*Neurology* 2013;81:e29-514

**This information is current as of January 1, 2013**

**Updated Information & Services**

including high resolution figures, can be found at:  
<http://n.neurology.org/content/81/5.full>

**Permissions & Licensing**

Information about reproducing this article in parts (figures, tables) or in its entirety can be found online at:  
[http://www.neurology.org/about/about\\_the\\_journal#permissions](http://www.neurology.org/about/about_the_journal#permissions)

**Reprints**

Information about ordering reprints can be found online:  
<http://n.neurology.org/subscribers/advertise>

*Neurology*® is the official journal of the American Academy of Neurology. Published continuously since 1951, it is now a weekly with 48 issues per year. Copyright . All rights reserved. Print ISSN: 0028-3878. Online ISSN: 1526-632X.

