Giant spinal cord ependymoma with CSF spread

Figure 1 Spinal cord ependymoma images



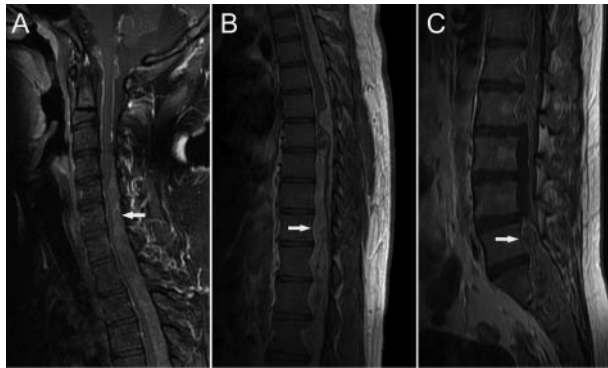

Sagittal T1-weighted spine MRI (A–C) demonstrates an intradural extramedullary mass with inhomogeneous enhanced signal, extending from the C4 level to the distal spinal column (white arrow). No lesions were detected only at the C1 level to the C3 level (A, black arrow).

Figure 2 Imaging of cranial MRI and histopathology



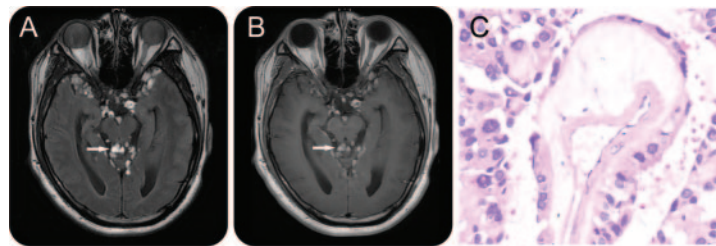

Axial T2 (A) and T1-weighted (B) MRI of the brain show scattered nodular lesions hyperintense on the fluid-attenuated inversion recovery image and with mild contrast enhancement (white arrow). Photomicrograph (C) reveals the tumor cells were formed papillary structures. Mucoid material between tumor cells and blood vessels was seen (400 \times).

A 20-year-old man presented with a 1-month history of increasing right leg weakness and numbness. There was a spinal enhancing mass from C4 distally (figure 1, A–C) with intracranial dissemination (figure 2, A and B). The patient underwent a 1-stage resection to the greatest extent possible for preservation of function, followed by radiation therapy. Pathology confirmed a diagnosis of myxopapillary ependymoma, WHO grade 1 (figure 2C). Ependymomas of the spinal cord extending to more than 10 vertebral segments are rare,¹ and gross total resection has no advantages compared with subtotal resection with radiation therapy.²

Xing Su, MD, Qing-Feng Huang, MD, Wei Shi, MD, Jian-Guo Chen, MD, Jian Chen, MD, Nantong, China

Author contributions: Xing Su: drafting/revising the manuscript, study concept or design. Jian Chen: study concept or design and study supervision. Qing-Feng Huang: analysis or acquisition of data. Wei Shi: revising the manuscript. Jian-Guo Chen: analysis or interpretation of the data.

The authors report no disclosures relevant to the manuscript. Go to Neurology.org for full disclosures.

Correspondence & reprint requests to Dr. Chen: ntchenjian9079@163.com

1. Gangemi M, Maiuri F, Donati PA, Sigona L, Testa V. Giant spinal cord ependymoma in a child: case report. *J Neurosurg* 1996;40:71–75.
2. Kucia EJ, Maughan PH, Kakarla UK, Bambakidis NC, Spetzler RF. Surgical technique and outcomes in the treatment of spinal cord ependymomas: part II: myxopapillary ependymoma. *Neurosurgery* 2011;68:90–94.

Neurology[®]

Giant spinal cord ependymoma with CSF spread

Xing Su, Qing-Feng Huang, Wei Shi, et al.

Neurology 2012;79;1409

DOI 10.1212/WNL.0b013e31826c1b68

This information is current as of September 24, 2012

Updated Information & Services	including high resolution figures, can be found at: http://n.neurology.org/content/79/13/1409.full
References	This article cites 2 articles, 0 of which you can access for free at: http://n.neurology.org/content/79/13/1409.full#ref-list-1
Subspecialty Collections	This article, along with others on similar topics, appears in the following collection(s): All Spinal Cord http://n.neurology.org/cgi/collection/all_spinal_cord MRI http://n.neurology.org/cgi/collection/mri Nerve tumor http://n.neurology.org/cgi/collection/nerve_tumor Spinal cord tumor http://n.neurology.org/cgi/collection/spinal_cord_tumor Surgical therapy-tumor http://n.neurology.org/cgi/collection/surgical_therapytumor
Permissions & Licensing	Information about reproducing this article in parts (figures, tables) or in its entirety can be found online at: http://www.neurology.org/about/about_the_journal#permissions
Reprints	Information about ordering reprints can be found online: http://n.neurology.org/subscribers/advertise

Neurology® is the official journal of the American Academy of Neurology. Published continuously since 1951, it is now a weekly with 48 issues per year. Copyright © 2012 by AAN Enterprises, Inc.. All rights reserved. Print ISSN: 0028-3878. Online ISSN: 1526-632X.

