

# Teaching *NeuroImage*: Oculomasticatory myorhythmia

## Pathognomonic phenomenology of Whipple disease



Fredy J. Revilla, MD  
Rafael de la Cruz, MD  
Nancy Khardori, MD,  
FACP  
Alberto J. Espay, MD,  
MSc

Address correspondence and  
reprint requests to Dr. Alberto  
J. Espay, University of  
Cincinnati, 231 Albert Sabin  
Way, MSB 4503, Cincinnati,  
OH 45267-0525  
alberto.espay@uc.edu

A 41-year-old patient developed diplopia, imbalance, and weight loss. Examination showed pendular vergence oscillations of the eyes and synchronous contractions of the masticatory but not palatal muscles, i.e., oculomasticatory myorhythmia (OMM; figure). There was complete supranuclear vertical and, to a lesser extent, horizontal gaze palsy. The remainder of the examination was unremarkable. Brain MRI was normal. OMM is pathognomonic of Whipple disease.<sup>1</sup> In its presence, neither jejunal biopsy nor blood or CSF PCR of

*Tropheryma whippelii* is necessary for the initiation of trimethoprim-sulfamethoxazole.<sup>2</sup> This patient became symptom free after 6 months of treatment. Video footage of the typical presentation should assist clinicians in recognizing this highly treatable neurologic disorder.

### REFERENCES

1. Schwartz MA, Selhorst JB, Ochs AL, et al. Oculomasticatory myorhythmia: a unique movement disorder occurring in Whipple's disease. *Ann Neurol* 1986;20:677-683.
2. Louis ED, Lynch T, Kaufmann P, Fahn S, Odel J. Diagnostic guidelines in central nervous system Whipple's disease. *Ann Neurol* 1996;40:561-568.

**Figure** Divergent and convergent ocular oscillations and attempts to upgaze and downgaze



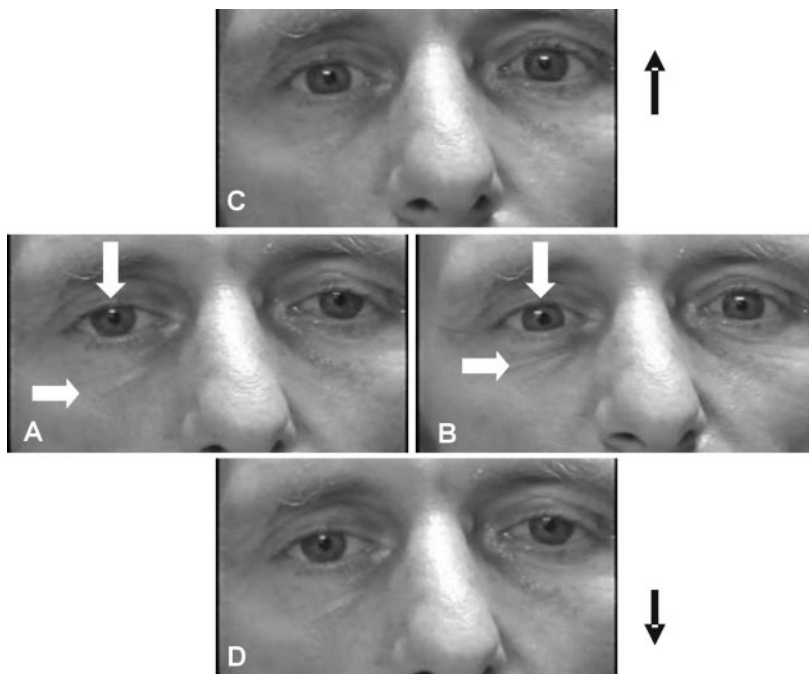

Episodes of divergent (A) and convergent (B) ocular oscillations can be appreciated in primary gaze (the corneal light is displaced laterally from A to B). Note the elevation of the inferior eyelid crease (horizontal arrow, A to B), indicating contraction of the levator labii muscles, synchronous with the convergent ocular movements. Attempts to upgaze (C) and downgaze (D) are ineffective.

From the Department of Neurology (F.J.R., A.J.E.), Movement Disorders Center, University of Cincinnati, OH; Division of Infectious Diseases (R.d.l.C.), Capitol Community Health Center, Springfield, IL; and Department of Medicine (N.K.), Division of Infectious Diseases, Southern Illinois University, Springfield.

*Disclosure:* The authors report no conflicts of interest.

# Neurology<sup>®</sup>

## Teaching *NeuroImage*: Oculomasticatory myorhythmia: Pathognomonic phenomenology of Whipple disease

Fredy J. Revilla, Rafael de la Cruz, Nancy Khardori, et al.

*Neurology* 2008;70:e25

DOI 10.1212/01.wnl.0000287142.16160.0f

This information is current as of February 4, 2008

<b>Updated Information &amp; Services</b>	including high resolution figures, can be found at: <a href="http://n.neurology.org/content/70/6/e25.full">http://n.neurology.org/content/70/6/e25.full</a>
<b>Supplementary Material</b>	Supplementary material can be found at: <a href="http://n.neurology.org/content/suppl/2008/02/03/70.6.e25.DC1">http://n.neurology.org/content/suppl/2008/02/03/70.6.e25.DC1</a>
<b>References</b>	This article cites 2 articles, 0 of which you can access for free at: <a href="http://n.neurology.org/content/70/6/e25.full#ref-list-1">http://n.neurology.org/content/70/6/e25.full#ref-list-1</a>
<b>Citations</b>	This article has been cited by 1 HighWire-hosted articles: <a href="http://n.neurology.org/content/70/6/e25.full##otherarticles">http://n.neurology.org/content/70/6/e25.full##otherarticles</a>
<b>Subspecialty Collections</b>	This article, along with others on similar topics, appears in the following collection(s): <b>All Clinical Neurology</b> <a href="http://n.neurology.org/cgi/collection/all_clinical_neurology">http://n.neurology.org/cgi/collection/all_clinical_neurology</a> <b>All Infections</b> <a href="http://n.neurology.org/cgi/collection/all_infections">http://n.neurology.org/cgi/collection/all_infections</a> <b>All Medical/Systemic disease</b> <a href="http://n.neurology.org/cgi/collection/all_medical_systemic_disease">http://n.neurology.org/cgi/collection/all_medical_systemic_disease</a> <b>Nystagmus</b> <a href="http://n.neurology.org/cgi/collection/nystagmus">http://n.neurology.org/cgi/collection/nystagmus</a>
<b>Permissions &amp; Licensing</b>	Information about reproducing this article in parts (figures, tables) or in its entirety can be found online at: <a href="http://www.neurology.org/about/about_the_journal#permissions">http://www.neurology.org/about/about_the_journal#permissions</a>
<b>Reprints</b>	Information about ordering reprints can be found online: <a href="http://n.neurology.org/subscribers/advertise">http://n.neurology.org/subscribers/advertise</a>

*Neurology*® is the official journal of the American Academy of Neurology. Published continuously since 1951, it is now a weekly with 48 issues per year. Copyright . All rights reserved. Print ISSN: 0028-3878. Online ISSN: 1526-632X.

