Schwannomatosis

Figure T2-weighted fat-saturated MR images showing multiple bilateral masses along the cervical, brachial (A), and sciatic nerves (B)



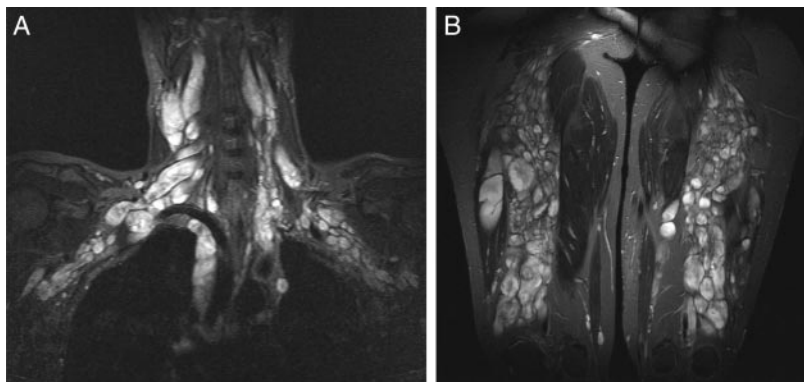

A 41-year-old man with a long history of von Recklinghausen disease presented with progressive bilateral leg pain. Clinical examination showed a severe bilateral paresis of ankle dorsiflexion. Achilles tendon reflexes were absent, while the patellar tendon reflex responses were weak. Furthermore, atrophy of the small muscles of the left hand and forearm was identified, accompanied by a mild to moderate paresis of the finger movements and hand flexion. The biceps tendon and radial periosteal reflexes were obtained weakly while the triceps tendon reflexes and Tromner were absent. Finally, multiple typical cutaneous neurofibromas and café-au-lait spots were seen.

MRI scans revealed ubiquitous solid masses, especially along the cervical, brachial, and sciatic nerves (figure).

The classic form of von Recklinghausen disease includes the development of neurofibromas.¹ In our case these were innumerable, so that the term schwannomatosis seems to be justified.

Alexey Surov, MD, Malte Kornhuber, MD, and Curd Behrmann, MD, Halle (Saale), Germany

Disclosure: The authors report no conflicts of interest.

Address correspondence and reprint requests to Dr. Alexey Surov, Department of Radiology, Martin-Luther-University Halle-Wittenberg, Ernst-Grube-Str. 40, D-06097 Halle (Saale), Germany; alex.surov@medizin.uni-halle.de

1. Yohay K. Neurofibromatosis types 1 and 2. *Neurologist* 2006;12:86–93.

Neurology®

Schwannomatosis

Alexey Surov, Malte Kornhuber and Curd Behrmann

Neurology 2008;70;1574

DOI 10.1212/01.wnl.0000310639.66750.c6

This information is current as of April 21, 2008

Updated Information & Services	including high resolution figures, can be found at: http://n.neurology.org/content/70/17/1574.full
References	This article cites 1 articles, 0 of which you can access for free at: http://n.neurology.org/content/70/17/1574.full#ref-list-1
Citations	This article has been cited by 1 HighWire-hosted articles: http://n.neurology.org/content/70/17/1574.full##otherarticles
Subspecialty Collections	This article, along with others on similar topics, appears in the following collection(s): MRI http://n.neurology.org/cgi/collection/mri
Permissions & Licensing	Information about reproducing this article in parts (figures, tables) or in its entirety can be found online at: http://www.neurology.org/about/about_the_journal#permissions
Reprints	Information about ordering reprints can be found online: http://n.neurology.org/subscribers/advertise

Neurology® is the official journal of the American Academy of Neurology. Published continuously since 1951, it is now a weekly with 48 issues per year. Copyright . All rights reserved. Print ISSN: 0028-3878. Online ISSN: 1526-632X.

