

# Thallium intoxication with metallic skin discoloration

**Figure** Eczematous metallic skin lesions on the lower part of the face observed about 10 days after thallium poisoning



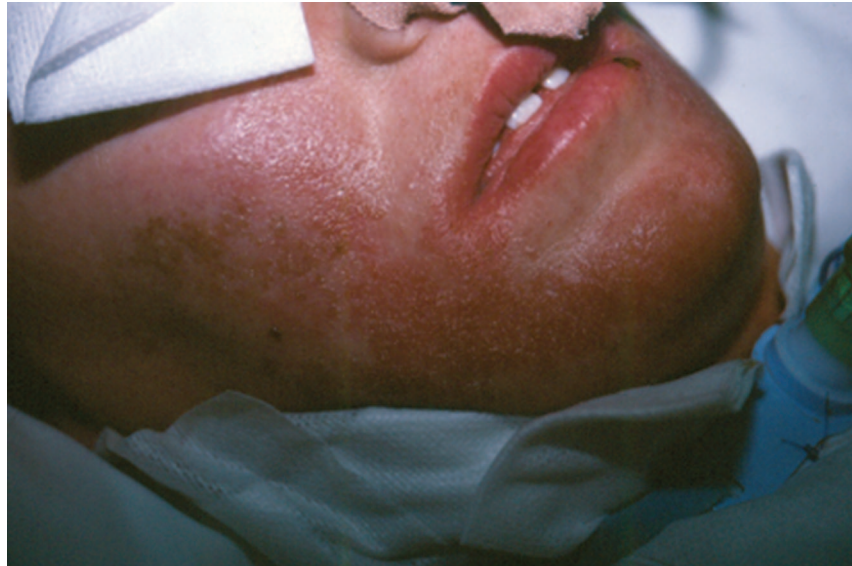

A 40-year-old woman was admitted to the hospital with painful paresthesias after drinking brandy and red wine containing thallium. A severe acute axonal sensorimotor neuropathy was diagnosed. She rapidly deteriorated and became comatose within less than a week.<sup>1</sup> Metallic skin discoloration and darkening of the cheek and chin areas was observed (figure). Two weeks after thallium ingestion patchy hair loss was noted. She died from multiple organ failure after 25 days in the hospital.

Alopecia is the classic sign of thallium poisoning starting 2 to 4 weeks after ingestion.<sup>1</sup> Skin changes precede hair loss and are an earlier diagnostic sign.<sup>2</sup>

The beverages contained large amounts of thallium sulfate and a former friend was later convicted of murder.

*Jan O. Aasly, MD, PhD, Trondheim, Norway*

*Disclosure:* The author reports no conflicts of interest.

Address correspondence and reprint requests to Dr. Jan O. Aasly, Department of Neurology, St. Olav's Hospital, Edvard Griegs gt. 8, N-7006 Trondheim, Norway; Jan.Aasly@ntnu.no

## REFERENCES

1. Kuo HC, Huang CC, Tsai YT, Chu CC, Hsieh ST, Chu NS. Acute painful neuropathy in thallium poisoning. *Neurology* 2005;65:302–304.
2. Tromme I, Van Neste D, Dobbelaere F, et al. Skin signs in the diagnosis of thallium poisoning. *Br J Dermatol* 1998;138:321–325.

# Neurology<sup>®</sup>

## Thallium intoxication with metallic skin discoloration

Jan O. Aasly

*Neurology* 2007;68;1869

DOI 10.1212/01.wnl.0000266596.53985.8e

**This information is current as of May 21, 2007**

<b>Updated Information &amp; Services</b>	including high resolution figures, can be found at: <a href="http://n.neurology.org/content/68/21/1869.full">http://n.neurology.org/content/68/21/1869.full</a>
<b>References</b>	This article cites 2 articles, 1 of which you can access for free at: <a href="http://n.neurology.org/content/68/21/1869.full#ref-list-1">http://n.neurology.org/content/68/21/1869.full#ref-list-1</a>
<b>Subspecialty Collections</b>	This article, along with others on similar topics, appears in the following collection(s): <b>All Imaging</b> <a href="http://n.neurology.org/cgi/collection/all_imaging">http://n.neurology.org/cgi/collection/all_imaging</a> <b>Coma</b> <a href="http://n.neurology.org/cgi/collection/coma">http://n.neurology.org/cgi/collection/coma</a> <b>Forensic neurology</b> <a href="http://n.neurology.org/cgi/collection/forensic_neurology">http://n.neurology.org/cgi/collection/forensic_neurology</a> <b>Other toxicology</b> <a href="http://n.neurology.org/cgi/collection/other_toxicology">http://n.neurology.org/cgi/collection/other_toxicology</a> <b>Peripheral neuropathy</b> <a href="http://n.neurology.org/cgi/collection/peripheral_neuropathy">http://n.neurology.org/cgi/collection/peripheral_neuropathy</a>
<b>Permissions &amp; Licensing</b>	Information about reproducing this article in parts (figures, tables) or in its entirety can be found online at: <a href="http://www.neurology.org/about/about_the_journal#permissions">http://www.neurology.org/about/about_the_journal#permissions</a>
<b>Reprints</b>	Information about ordering reprints can be found online: <a href="http://n.neurology.org/subscribers/advertise">http://n.neurology.org/subscribers/advertise</a>

*Neurology*® is the official journal of the American Academy of Neurology. Published continuously since 1951, it is now a weekly with 48 issues per year. Copyright . All rights reserved. Print ISSN: 0028-3878. Online ISSN: 1526-632X.

