



Brain atrophy after immunoablation and stem cell transplantation in multiple sclerosis

Abstract—The authors measured brain atrophy in nine patients undergoing immunoablation and autologous hematopoietic stem cell transplantation for multiple sclerosis. From baseline to 1 month after treatment, atrophy was 10 times faster than before treatment. A patient with non-CNS lymphoma showed comparable acute brain atrophy after analogous therapy. These observations suggest that brain atrophy after immunoablation may not be due entirely to the resolution of edema but may be related to chemotoxicity.

NEUROLOGY 2006;66:1935–1937

J.T. Chen, MEng; D.L. Collins, PhD; H.L. Atkins, MD; M.S. Freedman, MD; A. Galal, MD; D.L. Arnold, MD; and the Canadian MS BMT Study Group

Brain atrophy occurs at a faster rate than normal in patients with multiple sclerosis (MS) and may be accelerated in the year after initiation of immunomodulatory therapy¹—a phenomenon that is often attributed to the resolution of edema.

To explore the nature of the changes in brain volume after anti-inflammatory therapy, we measured global brain volume changes on MRI scans of patients with aggressive MS being treated with immunoablation and autologous hematopoietic stem cell transplantation (AHSCT). We also measured brain volume changes on MRI scans of a patient with lymphoma that did not involve the CNS and who was undergoing a similar treatment.

Methods. We studied nine secondary progressive (SP) MS patients with active disease who were participating in a tricerter phase II trial of immunoablation followed by AHSCT.²

Stem cell mobilization was achieved with IV cyclophosphamide (4.5 g/m²) and 10 days of granulocyte colony-stimulating factor (10 μg/kg/day). Immunoablation was accomplished using IV cyclophosphamide (200 mg/kg), dose-adjusted oral busulfan (maximum 16 mg/kg) and rabbit antithymocyte globulin (5 mg/kg).² Solu-Medrol was administered for 4 days during the conditioning regimen.

A 54-year-old man with non-Hodgkin lymphoma and no CNS involvement was followed up after chemotherapy (IV busulfan: 12.8 mg/kg [total = 845 mg]; IV cyclophosphamide: 120 mg/kg [total = 7,920 mg]; dose-adjusted IV methotrexate: 45 mg/m² [total = 76 mg]; cyclosporine: 1.5 mg/kg every 12 hours from day -1) and allogeneic bone marrow transplantation (BMT).

MRI scans included T1-weighted and dual spin-echo (PD/T2-weighted) sequences acquired at baseline and serially after treatment as previously described.³ In two cases, the earliest baseline scans were performed more than 12 months before the last baseline scan because of delays in the study.

The rate of brain atrophy was calculated using SIENA⁴ (<http://www.fmrib.ox.ac.uk/fsl>).

From McConnell Brain Imaging Centre, Montreal Neurological Institute and Hospital, Montreal, Quebec, Canada (J.T.C., D.L.C., D.L.A.); The Ottawa Hospital-General Campus, Ottawa, Ontario, Canada (H.L.A., M.S.F.); and McGill University Health Centre Stem Cell Transplant Program, McGill University, Montreal, Quebec, Canada (A.G.).

The Canadian MS Bone Marrow Study is funded by The Multiple Sclerosis Scientific Research Foundation.

Disclosure: The authors report no conflicts of interest.

Received September 5, 2005. Accepted in final form March 10, 2006.

Address correspondence and reprint requests to Dr. D.L. Arnold, Montreal Neurological Institute, 3801 University, WB 321, Montreal, QC, H3A 2B4, Canada; e-mail: doug@mrs.mni.mcgill.ca

Gadolinium-enhancing lesions were segmented manually, and T2-weighted lesion volume (T2LV) was quantified automatically using a Bayesian classifier followed by manual correction. A simplified estimation of T2-relaxation maps were calculated based on a single-exponential fit of the image intensities of the dual spin-echo sequence.

Results. The patient demographics and rates of atrophy at baseline and 1 month after AHSCT are shown in the table. Atrophy (brain volume loss) is reported as a positive percentage change. The entire therapy (stem cell mobilization, immunoablation, and AHSCT), resulted in a decrease of brain volume by a median value of 3.2% (interquartile range [IQR] = 2.6 to 3.4%/year, n = 5) during a median time interval of 2.4 months, which represents a median annualized rate of atrophy of 15.1%/year (IQR = 12.9 to 16.4%/year, n = 5) which is higher than baseline ($p < 0.001$). During the same interval, on average there was either no significant change or slight increases in the simplified estimated T2-relaxation times. The rates of atrophy after the acute period were slightly slower than but not significantly different from baseline (figure).

Relation of atrophy to inflammation. Brain atrophy after treatment exceeded concurrent decreases in T2LV by 2- to 20-fold, suggesting that resolution of edema in lesions was not solely responsible for the acute brain atrophy.

To assess a possible direct toxic effect of the immunoablation on the brain, we measured brain volume change in a patient with lymphoma without CNS involvement who underwent analogous treatment. Baseline measurements in this patient were stable. During the treatment interval (baseline to 3 months after immunoablation and transplantation), the patient showed an annualized rate of atrophy of 6.0%/year, which was within the range of atrophy measurements in the MS patients during a similar treatment interval. This patient continued to show a high rate of brain atrophy during the subsequent 3 to 6 months, which again was similar to atrophy measured in the MS patients during a similar interval.

Discussion. We found that substantial brain atrophy (median 3.2% over median 2.4 months) occurred acutely after immunoablation and AHSCT in patients with MS and BMT in a patient with lymphoma without preexisting CNS disease.

Decreases in brain volume can be associated with a decrease in the volume of cellular components or a loss of water without tissue loss, often called “pseudatrophy.” Dehydration associated with acute

Table Subject demographics

Demographics	
Age, mean (range), y	32 (26–40)
Sex, F:M	5:4
EDSS, median (range)	6 (4–6)
Disease duration, mean (range), y	6 (2–10)
MRI at baseline	
Volume of T2-weighted lesions, mean (range), cc	36.87 (13.84–84.40)
Number of patients with Gd ⁺ lesions	4
Number of Gd ⁺ lesions, median (range)	10 (0–23)
Volume of Gd ⁺ lesions, cc, mean (range)	0.76 (0–5.72)
Rate of atrophy, annualized median (interquartile range), (%)/y	1.4 (–1.3 to 1.6)
MRI after treatment	
Number of patients with Gd ⁺ lesions	0
Rate of atrophy from pretreatment to 1 mo after AHSCT, annualized median (interquartile range), (%)/y	15.1 (12.9–16.4)

AHSCT = autologous hematopoietic stem cell transplantation; EDSS = Expanded Disability Status Scale; Gd⁺ = gadolinium-enhancing.

illness or medication could cause acute reversible brain volume change. We do not believe that atrophy in our patients was secondary to water shifts, because patients were in dedicated transplant centers

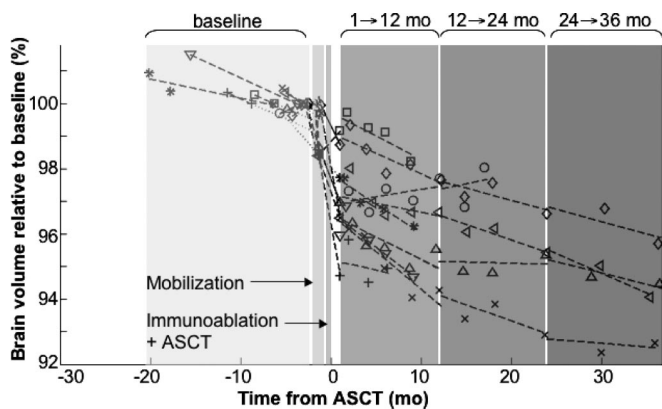

Figure. The evolution of brain atrophy from baseline until 3 years after transplantation. Brain volume and time expressed relative to last baseline MRI. Dashed lines represent linear least-squares fit of the data at baseline, 1–12 months, 12–24 months, and 24–36 months. Dotted lines at the linear extrapolation of the baseline fit to the start of stem cell mobilization. The rates of atrophy after the acute interval were not significantly different from baseline (1–12 months: median = 1.6%/year, interquartile range [IQR] = 0.7 to 1.9, $n = 9$; 12–24 months: median = 0.9%/year, IQR = –0.1 to 1.1, $n = 5$; 24–36 months: median = 0.8%/year, IQR = 0.5 to 1.2, $n = 4$). Because of the staggered entry in the trial, full MRI follow-up is not available for all patients. ASCT = autologous stem cell transplantation.

that carefully maintained nutritional and hydration status during the acute phase of their treatment, and changes in body weight during the acute period were not consistently associated with the magnitude of acute changes in brain volume. In addition, simplified estimates of T2-relaxation times did not show the decreases that would be expected with loss of tissue water. To explore whether the resolution of edema in lesions might be the explanation for the brain volume changes observed,⁵ we compared the change in T2LV during the acute interval with the change in brain volume. Brain volume loss exceeded the change in T2LV by 2- to 20-fold. Therefore, resolution of focal edema associated with lesions is not likely to explain the acute atrophy observed. We also considered the possibility that resolution of diffuse inflammatory edema involving normal-appearing brain tissue could result in pseudoatrophy. The average change in simplified estimates of T2-relaxation times in normal-appearing brain tissue during the acute interval did not show the decreases that would be expected with resolution of diffuse inflammatory edema. In addition, we obtained MRI scans from a patient with lymphoma without CNS involvement, before and after immunoablation and allogeneic bone marrow transplantation. This patient showed acute brain atrophy comparable to that in the transplanted MS patients. This suggests that the brain volume change observed in the MS patients also may not be simply related to the resolution of edema; toxicity of the therapy, which included cyclophosphamide and busulfan (as well as steroids and other concomitant medications), likely contributed. Cerebral toxicity of chemotherapy is a known complication of such therapy.^{6–9}

The observation of rapid brain atrophy from baseline to 1 month after immunoablation suggests that yearly measurement of brain atrophy may not be optimal for assessing brain volume changes after therapeutic intervention. Measurements early after therapeutic intervention can distinguish treatment-related changes and establish a new baseline for ongoing atrophy.

Acknowledgment

The authors thank the Canadian MS BMT Study Group for their help with this study: Dr. H.L. Atkins (University of Ottawa, Ottawa), Dr. M.S. Freedman (University of Ottawa, Ottawa), Dr. J.P. Antel (McGill University, Montreal), Dr. D.L. Arnold (McGill University, Montreal), Dr. A. Bar-Or (McGill University, Montreal), Dr. I. Bence-Bruckler (University of Ottawa, Ottawa), Dr. P. Duquette (Université de Montréal, Montreal), Dr. L. Huebsch (University of Ottawa, Ottawa), Dr. P. Laneville (McGill University, Montreal), Dr. Y. Lapierre (McGill University, Montreal), Dr. H. Messner (University of Toronto, Toronto), Dr. R. Pierre Sekaly (Université de Montréal, Montreal), Dr. P. O'Connor (University of Toronto, Toronto), M. Halpenny (Canadian Blood Services, Ottawa), Dr. H.J. Kim (McGill University, Montreal), M. Bowman (The Ottawa Hospital, Ottawa), and G. Théorêt (The Ottawa Hospital, Ottawa). The authors also thank the McGill University Hospital Centre Stem Cell Transplant Program coordinator, Y. Rousseau.

References

1. Rudick RA, Fisher E, Lee JC, Simon J, Jacobs L. Use of the brain parenchymal fraction to measure whole brain atrophy in relapsing-remitting MS. *Neurology* 1999;53:1698–1704.
2. Freedman MS, Atkins HL, Arnold DL, Bowman MJ, Canadian MS BMT Study Group. Treatment of aggressive MS using immunoablative treatment with autologous stem cell rescue: one year clinical and laboratory follow-up of the first six treated patients. *Neurology* 2003;60 (suppl 1):A85. Abstract.
3. Chen JT, Collins DL, Freedman MS, et al. Local magnetization transfer ratio signal inhomogeneity is related to subsequent change in MTR in lesions and normal-appearing white-matter of multiple sclerosis patients. *Neuroimage* 2005;25:1272–1278.
4. Smith SM, Zhang Y, Jenkinson M, et al. Accurate, robust, and automated longitudinal and cross-sectional brain change analysis. *Neuroimage* 2002;17:479–489.
5. Inglese M, Mancardi GL, Pagani E, et al. Brain tissue loss occurs after suppression of enhancement in patients with multiple sclerosis treated with autologous haematopoietic stem cell transplantation. *J Neurol Neurosurg Psychiatry* 2004;75:643–644.
6. Stemmer SM, Stears JC, Burton BS, Jones RB, Simon JH. White matter changes in patients with breast cancer treated with high-dose chemotherapy and autologous bone marrow support. *AJNR Am J Neuroradiol* 1994;15:1267–1273.
7. Brown MS, Stemmer SM, Simon JH, et al. White matter disease induced by high-dose chemotherapy: longitudinal study with MR imaging and proton spectroscopy. *AJNR Am J Neuroradiol* 1998;19:217–221.
8. Jager HR, Williams EJ, Savage DG, et al. Assessment of brain changes with registered MR before and after bone marrow transplantation for chronic myeloid leukemia. *AJNR Am J Neuroradiol* 1996;17:1275–1282.
9. Prassopoulos P, Cavouras D, Evlogias N, Goufopoulos S. Brain atrophy in children undergoing systemic chemotherapy for extracranial solid tumors. *Med Pediatr Oncol* 1997;28:228–233.

NeuroImages

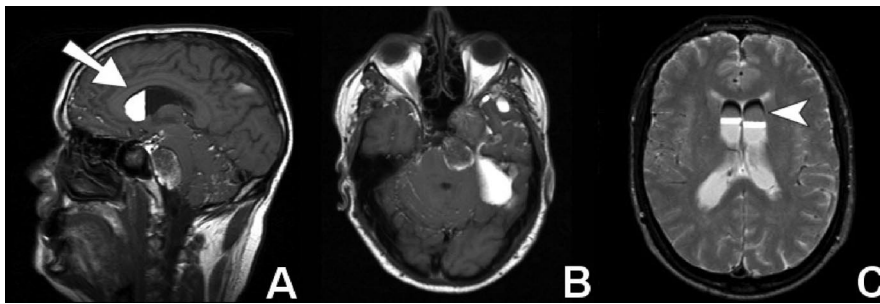

Figure. (A) Sagittal and (B) axial T1-weighted imaging (WI) demonstrate the mass to be heterogeneously hyperintense. Multiple focal areas of T1 shortening are present within the subarachnoid space. Note the presence of a fluid-fluid level into the ventricles (arrow). (C) Axial T2-WI shows a prominent chemical shift artifact (arrowhead) that confirms lipid content.

Intracranial dermoid cyst rupture with subarachnoid and intraventricular fat dissemination

Gerard Plans, MD; Alberto Aparicio, MD; and Carles Majós, PhD, Barcelona, Spain

A 53-year-old man presented with an abrupt onset of depressive syndrome with atypical features (depersonalization, dereal-

ization, and occasional disorientation). Neurologic examination revealed mild sensory loss in the first left trigeminal division and diminished swallowing reflex. Cranial MRI showed a ruptured left cerebello-pontine angle dermoid cyst extending to the middle cranial fossa (figure).

A retrosigmoid craniotomy allowed resection of the posterior fossa cyst, and pathologic analysis confirmed the diagnosis. Despite initial treatment with an external ventricular drainage, the patient developed hydrocephalus and finally needed a ventriculoperitoneal shunt. Six months after initial treatment, the patient has no psychotic symptoms and follows treatment with antidepressant drugs and valproate due to left temporal irritative activity. CT images of fat dissemination still persist.

Dermoid cysts account for 0.04 to 0.25% of all intracranial tumors. Their rupture is relatively rare.¹

Disclosure: The authors report no conflicts of interest.

Address correspondence and reprint requests to Dr. G. Plans Ahicart, Department of Neurosurgery, Hospital Universitari de Bellvitge, C/ Feixa Llarga s/n 08907 L'Hospitalet de Llobregat, Barcelona, Spain; e-mail: gerard_plans@eresmas.com

Copyright © 2006 by AAN Enterprises, Inc.

1. Stendel R, Pietilä TA, Lehmann K, Kurth R, Suess O, Brock M. Ruptured intracranial dermoid cysts. *Surg Neurol* 2002;57:391–398.

Neurology®

Intracranial dermoid cyst rupture with subarachnoid and intraventricular fat dissemination

Gerard Plans, Alberto Aparicio and Carles Majós

Neurology 2006;66;1937

DOI 10.1212/01.wnl.0000210493.41193.6a

This information is current as of June 26, 2006

Updated Information & Services	including high resolution figures, can be found at: http://n.neurology.org/content/66/12/1937.full
References	This article cites 1 articles, 0 of which you can access for free at: http://n.neurology.org/content/66/12/1937.full#ref-list-1
Subspecialty Collections	This article, along with others on similar topics, appears in the following collection(s): All Oncology http://n.neurology.org/cgi/collection/all_oncology MRI http://n.neurology.org/cgi/collection/mri Primary brain tumor http://n.neurology.org/cgi/collection/primary_brain_tumor
Permissions & Licensing	Information about reproducing this article in parts (figures, tables) or in its entirety can be found online at: http://www.neurology.org/about/about_the_journal#permissions
Reprints	Information about ordering reprints can be found online: http://n.neurology.org/subscribers/advertise

Neurology® is the official journal of the American Academy of Neurology. Published continuously since 1951, it is now a weekly with 48 issues per year. Copyright . All rights reserved. Print ISSN: 0028-3878. Online ISSN: 1526-632X.

