

References

1. Brey RL, Escalante A. Neurological manifestations of antiphospholipid antibody syndrome. *Lupus* 1998;7:67–74.
2. Valdeoriola F. Movement disorders of autoimmune origin. *J Neurol* 1999;246:423–431.
3. Cervera R, Asherson RA, Font J, et al. Chorea in the antiphospholipid syndrome. *Medicine (Baltimore)* 1997;76:203–212.
4. Van Horn G, Arnett FC, Dimachkie MM. Reversible dementia and chorea in a young woman with the lupus anticoagulant. *Neurology* 1996;46:1599–1603.
5. Sundén-Cullberg J, Tedroff J, Aquilonius S-M. Reversible chorea in primary antiphospholipid syndrome. *Mov Disord* 1998;13:147–149.
6. Furie R, Ishikawa T, Dhawan V, Eidelberg D. Alternating hemichorea in primary antiphospholipid syndrome: evidence for contralateral striatal hypermetabolism. *Neurology* 1994;44:2197–2199.

NeuroImages

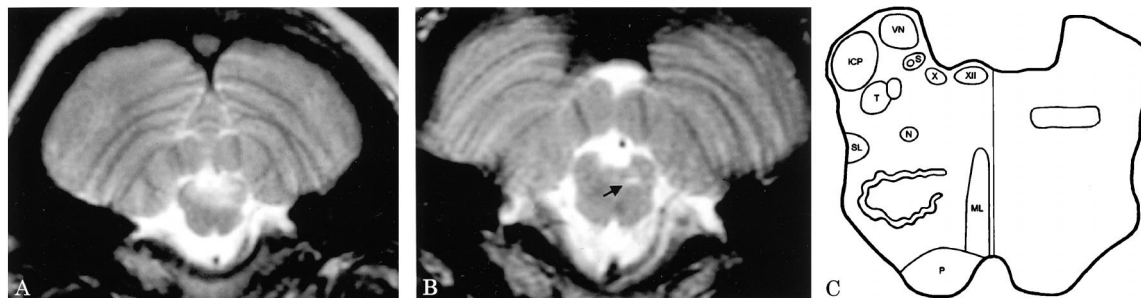

Figure. (A) T2-weighted MRI at initial presentation shows an extensive brainstem low signal abnormality consistent with demyelination. Follow-up image 8 months later (B) shows a small residual area of increased T2 signal at the “sneeze center” only (arrow). Images are displayed according to anatomic, rather than radiologic, convention (dorsal aspect uppermost). (C) Diagram demonstrates the location of the lesion in the “sneeze center” in the rostral dorsolateral medulla (right) and the approximate positions of major brainstem nuclei and tracts (left). ICP = inferior cerebellar peduncle, ML = medial lemniscus, N = nucleus ambiguus, P = pyramid, S = solitary nucleus and tract, SL = spinal lemniscus, T = trigeminal tract and nucleus (adjacent), VN = vestibular nuclei, X = dorsal vagal nucleus, XII = hypoglossal nucleus.

Localization of the “sneeze center”

John N. Fink, MBChB, Brookline, MA

The existence of distinct sneeze-evoking centers in the brainstem has been demonstrated in cats, represented bilaterally along the ventromedial spinal trigeminal nuclei and in the adjacent pontomedullary lateral reticular formation.¹ In humans, unilateral damage to the sneeze center in cases of lateral medullary syndrome has resulted in inability to sneeze.² The case presented here demonstrates the localization of the sneeze center in humans with more precision.

A 23-year-old woman presented with 10 days of progressive numbness of the face and arms, diplopia, oscillopsia, and dysphagia. She reported an inability to sneeze or yawn and meals were followed by 5 minutes of hiccups. She had a history of venous thrombosis and a family history of systemic lupus erythematosus (SLE). General examination was remarkable for malar rash. On neurologic examination there was upbeat nystagmus but normal range of eye movement. Left facial sensation was reduced. Facial move-

ment and hearing were normal. Palatal sensation was intact but movement was absent. Cough, swallowing, and tongue movements were impaired. Touch and pin sensation were reduced in the arms but there were no other long-tract signs. MRI revealed evidence of extensive brainstem demyelination, but no other abnormalities (figure). The diagnosis of SLE was supported by positive ANA and anti-Ro antibodies. CSF was acellular; oligoclonal bands were not present. She was treated with IV methylprednisolone, followed by oral prednisone. Eight months later her only symptom was persistent inability to sneeze. Nasal irritation resulted in a strong desire to sneeze and she was able to mimic a sneeze voluntarily, but without relief of symptoms. The examination was otherwise normal. Repeat MRI (see the figure) demonstrated a small residual abnormality in the rostral dorsolateral medulla only, where the “sneeze center” has been predicted.^{1,2}

1. Nonaka S, Unno T, Ohta Y, Mori S. Sneeze-evoking region within the brainstem. *Brain Res* 1990;511:265–270.
2. Hersch M. Loss of ability to sneeze in lateral medullary syndrome. *Neurology* 2000;54:520–521.

Neurology[®]

Localization of the "sneeze center"

Neurology 2001;56;138
DOI 10.1212/WNL.56.1.138

This information is current as of January 9, 2001

Updated Information & Services	including high resolution figures, can be found at: http://n.neurology.org/content/56/1/138.full
Citations	This article has been cited by 1 HighWire-hosted articles: http://n.neurology.org/content/56/1/138.full##otherarticles
Permissions & Licensing	Information about reproducing this article in parts (figures, tables) or in its entirety can be found online at: http://www.neurology.org/about/about_the_journal#permissions
Reprints	Information about ordering reprints can be found online: http://n.neurology.org/subscribers/advertise

Neurology® is the official journal of the American Academy of Neurology. Published continuously since 1951, it is now a weekly with 48 issues per year. Copyright . All rights reserved. Print ISSN: 0028-3878. Online ISSN: 1526-632X.

